Predictors of Retinal Atrophy in Multiple Sclerosis:  
A Longitudinal Study Using Spectral Domain  
Optical Coherence Tomography with Segmentation  
Analysis

Raed Behbehani, Hussain Adnan, Abdullah Abu  
Al-Hassan, Ali Al-Salahat, Raed Alroughani



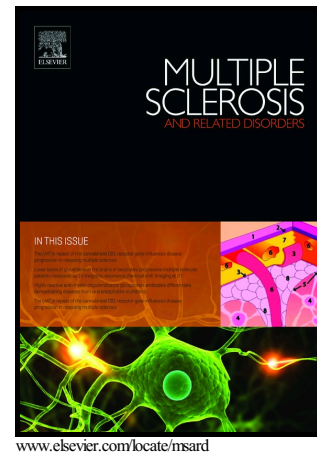

PII: S2211-0348(18)30055-5  
DOI: <https://doi.org/10.1016/j.msard.2018.02.010>  
Reference: MSARD773

To appear in: *Multiple Sclerosis and Related Disorders*

Received date: 3 December 2017  
Revised date: 16 January 2018  
Accepted date: 9 February 2018

Cite this article as: Raed Behbehani, Hussain Adnan, Abdullah Abu Al-Hassan, Ali Al-Salahat and Raed Alroughani, Predictors of Retinal Atrophy in Multiple Sclerosis: A Longitudinal Study Using Spectral Domain Optical Coherence Tomography with Segmentation Analysis, *Multiple Sclerosis and Related Disorders*, <https://doi.org/10.1016/j.msard.2018.02.010>

This is a PDF file of an unedited manuscript that has been accepted for publication. As a service to our customers we are providing this early version of the manuscript. The manuscript will undergo copyediting, typesetting, and review of the resulting galley proof before it is published in its final citable form. Please note that during the production process errors may be discovered which could affect the content, and all legal disclaimers that apply to the journal pertain.

# **Predictors of Retinal Atrophy in Multiple Sclerosis: A Longitudinal Study Using Spectral Domain Optical Coherence Tomography with Segmentation Analysis**

Raed Behbehani,<sup>1,5</sup> , Hussain Adnan,<sup>1</sup> Abdullah Abu Al-Hassan,<sup>1</sup> Ali Al-Salahat <sup>2</sup>, Raed Alroughani ,<sup>4,5</sup>

<sup>1</sup> Al-Bahar Ophthalmology Center, Ibn Sina Hospital, Kuwait

<sup>2</sup> Neurology Clinic, Dasman Institute, Dasman, Kuwait

<sup>3</sup> Neurology Department, Farwaniya Hospital , Kuwait

<sup>4</sup> Division of Neurology, Amiri Hospital, Sharq, Kuwait

<sup>5</sup> Division of Neurology, Department of Medicine, Amiri Hospital, Kuwait

Corresponding Author:

Raed Behbehani, FRCSC

P.O Box 1180,

Dasman 15462, Kuwait.

Tel: 965 2224 2999

Fax: 965 2249 2406

Email : rsbehbehani@gmail.com

**Keywords:** Optical Coherence tomography, Retinal Nerve Fiber Layer, Multiple Sclerosis, Axonal loss.

**Financial disclosure:** The authors have no conflict or any financial interest in any aspect of this manuscript.

Download English Version:

<https://daneshyari.com/en/article/8647447>

Download Persian Version:

<https://daneshyari.com/article/8647447>

[Daneshyari.com](https://daneshyari.com)