Author's Accepted Manuscript

A cerebral phenotype of chronic lymphocytic inflammation with pontine perivascular enhancement responsive to steroids: A case report and review of the literature

Sho Okune, Kazuhiro Ishii, Shogo Ouchi, Kazuki Sakakura, Masahide Matsuda, Akira Tamaoka



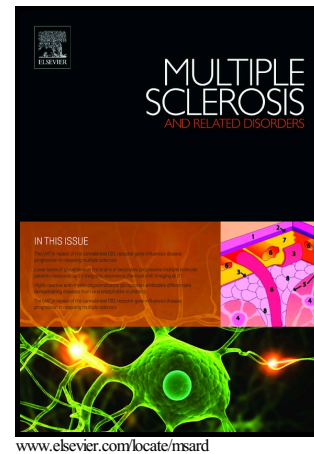

PII: S2211-0348(18)30025-7
DOI: <https://doi.org/10.1016/j.msard.2018.01.017>
Reference: MSARD750

To appear in: *Multiple Sclerosis and Related Disorders*

Received date: 7 November 2017
Revised date: 14 January 2018
Accepted date: 19 January 2018

Cite this article as: Sho Okune, Kazuhiro Ishii, Shogo Ouchi, Kazuki Sakakura, Masahide Matsuda and Akira Tamaoka, A cerebral phenotype of chronic lymphocytic inflammation with pontine perivascular enhancement responsive to steroids: A case report and review of the literature, *Multiple Sclerosis and Related Disorders*, <https://doi.org/10.1016/j.msard.2018.01.017>

This is a PDF file of an unedited manuscript that has been accepted for publication. As a service to our customers we are providing this early version of the manuscript. The manuscript will undergo copyediting, typesetting, and review of the resulting galley proof before it is published in its final citable form. Please note that during the production process errors may be discovered which could affect the content, and all legal disclaimers that apply to the journal pertain.

A cerebral phenotype of chronic lymphocytic inflammation with pontine perivascular enhancement responsive to steroids: A case report and review of the literature

Sho Okune, MD^a, Kazuhiro Ishii, MD, PhD^{a*}, Shogo Ouchi, MD^a, Kazuki Sakakura, MD^b, Masahide Matsuda, MD, PhD^b, Akira Tamaoka, MD, PhD^a

^aDepartment of Neurology, Division of Clinical Medicine, Faculty of Medicine, University of Tsukuba, Ten'nudai 1-1-1, Tsukuba, Ibaraki 305-8575, Japan. TEL: +81-29-853-3224, FAX: +81-29-853-3224

^bDepartment of Neurosurgery, Division of Clinical Medicine, Faculty of Medicine, University of Tsukuba, Ten'nudai 1-1-1, Tsukuba, Ibaraki 305-8575, Japan. TEL: +81-29-853-3224, FAX: +81-29-853-3224

Sho Okune, okune-koc@umin.ac.jp

Shogo Ouchi, s.ohuchi1989@gmail.com

Kazuki Sakakura, ksakakura-tuk@umin.ac.jp

Masahide Matsuda, m-matsuda@md.tsukuba.ac.jp

Akira Tamaoka, atamaoka@md.tsukuba.ac.jp

*Corresponding author: Kazuhiro Ishii, MD, PhD, Department of the Neurology, Division of Clinical Medicine, Faculty of Medicine, University of Tsukuba, Ten'nudai 1-1-1, Tsukuba, Ibaraki 305-8575, Japan. TEL: +81-29-853-3224; FAX: +81-29-853-3224. kazishii@md.tsukuba.ac.jp

Abstract

CLIPPERS (chronic lymphocytic inflammation with pontine perivascular enhancement responsive to steroids) is an inflammatory central nervous system disorder that gives rise to brainstem symptoms such as diplopia and articulatory disorders. It shows characteristic “salt-and-pepper” enhancing brainstem lesions on magnetic resonance imaging (MRI) scans. We present an unusual case of CLIPPERS, in which a 29-year-old man initially presented with a seizure. Brain MRI

Download English Version:

<https://daneshyari.com/en/article/8647566>

Download Persian Version:

<https://daneshyari.com/article/8647566>

[Daneshyari.com](https://daneshyari.com)