

Accepted Manuscript

Visualization of Acute Edema in the Left Atrial Myocardium after Radiofrequency Ablation: Application of a Novel High-Resolution 3-Dimensional Magnetic Resonance Imaging Sequence

Tarek Zghaib, MD, Ashkan A. Malayeri, MD, Esra G. Ipek, MD, Mohammadali Habibi, MD, Dong Huang, MD, Muhammad A. Balouch, MD, David A. Bluemke, MD, PhD, Hugh Calkins, MD, FHRS, Saman Nazarian, MD, PhD, FHRS, Stefan L. Zimmerman, MD

PII: S1547-5271(18)30213-3

DOI: [10.1016/j.hrthm.2018.03.010](https://doi.org/10.1016/j.hrthm.2018.03.010)

Reference: HRTHM 7513

To appear in: *Heart Rhythm*

Received Date: 10 January 2018

Please cite this article as: Zghaib T, Malayeri AA, Ipek EG, Habibi M, Huang D, Balouch MA, Bluemke DA, Calkins H, Nazarian S, Zimmerman SL, Visualization of Acute Edema in the Left Atrial Myocardium after Radiofrequency Ablation: Application of a Novel High-Resolution 3-Dimensional Magnetic Resonance Imaging Sequence, *Heart Rhythm* (2018), doi: 10.1016/j.hrthm.2018.03.010.

This is a PDF file of an unedited manuscript that has been accepted for publication. As a service to our customers we are providing this early version of the manuscript. The manuscript will undergo copyediting, typesetting, and review of the resulting proof before it is published in its final form. Please note that during the production process errors may be discovered which could affect the content, and all legal disclaimers that apply to the journal pertain.



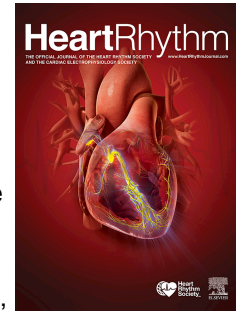

**Visualization of Acute Edema in the Left Atrial Myocardium after
Radiofrequency Ablation: Application of a Novel High-Resolution 3-
Dimensional Magnetic Resonance Imaging Sequence.**

Visualization of Post-Ablation LA Edema using T2-SPACE

Tarek Zghaib, MD*; Ashkan A. Malayeri, MD†; Esra G Ipek, MD*; Mohammadali Habibi, MD*; Dong Huang, MD*; Muhammad A. Balouch, MD*; David A. Bluemke, MD, PhD†; Hugh Calkins, MD, FHRS*; Saman Nazarian, MD, PhD, FHRS¶, Stefan L. Zimmerman, MD§.

*Division of Cardiology, Johns Hopkins University School of Medicine, Baltimore, MD; §Department of Radiology and Radiological Sciences, Johns Hopkins University School of Medicine, Baltimore, MD; †Radiology and Imaging Sciences, National Institutes of Health Clinical Center, Bethesda, MD; and ¶Division of Cardiology, University of Pennsylvania Perelman School of Medicine, Philadelphia, PA. Underlined authors equally contributed to this work.

Correspondence: Tarek Zghaib, MD. Division of Cardiology, Johns Hopkins University, Carnegie 592. 600 N Wolfe St, Baltimore, MD 21287. Tel: (202)763-1167. E-mail: tarek.z@jhmi.edu.

Download English Version:

<https://daneshyari.com/en/article/8660107>

Download Persian Version:

<https://daneshyari.com/article/8660107>

[Daneshyari.com](https://daneshyari.com)