

Accepted Manuscript

Prognostic Implications of Early Monomorphic and Non-Monomorphic Tachyarrhythmias in Patients Discharged with Acute Coronary Syndrome

Jo-Jo Hai, MBBS;, Ka-Chun Un, MBBS;, Chun-Ka Wong, MBBS;, Ka-Lam Wong, MBBS;, Zhe-Yu Zhang, BSc;, Pak-Hei Chan, MBBS;, Chu-Pak Lau, MD;, Chung-Wah Siu, MD;, Hung-Fat Tse, MD, PhD.

PII: S1547-5271(18)30113-9

DOI: [10.1016/j.hrthm.2018.02.016](https://doi.org/10.1016/j.hrthm.2018.02.016)

Reference: HRTM 7485

To appear in: *Heart Rhythm*

Received Date: 26 September 2017

Please cite this article as: Hai J-J, Un K-C, Wong C-K, Wong K-L, Zhang Z-Y, Chan P-H, Lau C-P, Siu C-W, Tse H-F, Prognostic Implications of Early Monomorphic and Non-Monomorphic Tachyarrhythmias in Patients Discharged with Acute Coronary Syndrome, *Heart Rhythm* (2018), doi: 10.1016/j.hrthm.2018.02.016.

This is a PDF file of an unedited manuscript that has been accepted for publication. As a service to our customers we are providing this early version of the manuscript. The manuscript will undergo copyediting, typesetting, and review of the resulting proof before it is published in its final form. Please note that during the production process errors may be discovered which could affect the content, and all legal disclaimers that apply to the journal pertain.



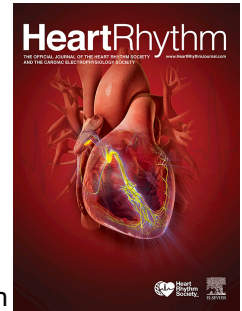

**Prognostic Implications of Early Monomorphic and Non-Monomorphic
Tachyarrhythmias in Patients Discharged with Acute Coronary Syndrome**

Jo-Jo Hai, MBBS;¹ Ka-Chun Un, MBBS;¹ Chun-Ka Wong, MBBS;¹ Ka-Lam Wong,
MBBS;¹ Zhe-Yu Zhang, BSc;¹ Pak-Hei Chan, MBBS;¹ Chu-Pak Lau, MD;¹ Chung-
Wah Siu, MD;¹ Hung-Fat Tse, MD, PhD.¹⁻³

¹Cardiology Division, Department of Medicine, Queen Mary Hospital, the University
of Hong Kong, Hong Kong SAR, China;

²Division of Cardiology, Department of Medicine, the University of Hong Kong
Shenzhen Hospital, China;

³Shenzhen Institutes of Research and Innovation, University of Hong Kong, China

Short Title: Prognostic of Early Ventricular Tachyarrhythmias

Word count: 4971.

Conflict of interest: None.

Address of Correspondence:

Hung-Fat Tse, MD, PhD
Cardiology Division,
Department of Medicine,
The University of Hong Kong
Room 1928, Block K, Queen Mary Hospital
102 Pokfulam Road
Hong Kong SAR, China.
Tel: (852) 2255-4694,
Fax: (852) 2818-6304,
E-mail: hftse@hku.hk

Download English Version:

<https://daneshyari.com/en/article/8660162>

Download Persian Version:

<https://daneshyari.com/article/8660162>

[Daneshyari.com](https://daneshyari.com)