

Atrial fibrillation originating from recipient left atrium after an orthotopic heart transplantation



Auroa Badin, MD, Jaret Tyler, MD, FHRS, Steven J. Kalbfleisch, MD, FHRS

From the Division of Cardiovascular Medicine, Department of Internal Medicine, Electrophysiology Section, Ross Heart Hospital, The Ohio State University Wexner Medical Center, Columbus, Ohio.

Introduction

Atrial fibrillation (AF) is rare in patients after orthotopic heart transplantation (OHT) and most commonly has been described in the setting of acute rejection or transplant vasculopathy.^{1–3} The principal reason postulated for the rarity of AF after OHT is the fact that the pulmonary veins and posterior left atrial (LA) wall are isolated as a direct result of the left atrioatrial anastomosis of the remnant LA cuff (which includes the recipient pulmonary veins) to the donor left atrium. Previous reports of late supraventricular tachycardias after OHT have described arrhythmias originating in the recipient atrium and conducting to the donor atrium, but in the vast majority of these reports the arrhythmia is a regular atrial tachycardia or flutter originating from the right atrium (RA).^{4,5}

Case report

A 67-year-old man presented with a recurrent irregular supraventricular tachycardia despite sotalol therapy. He had a history of ischemic cardiomyopathy and was status post OHT 2 years previously. The surgical technique used was a standard right bicaval and left atrioatrial anastomosis. At 1 year post transplant he was diagnosed with AF and was started on anticoagulation with warfarin and sotalol. He did not have hypertension, diabetes, or sleep apnea before or after heart transplantation and his pretransplant LA size by transthoracic echocardiography was normal. He had undergone evaluation by the heart transplant team and showed no signs of rejection or vasculopathy based on laboratory testing, right ventricular biopsy, and selective coronary angiography. Thyroid function was normal, and infection work-up and common cytologic testing including cytomegalovirus titers were negative. Because of progression of his tachycardia, which became incessantly repetitive despite antiarrhythmic therapy, he was referred for electrophysiological testing and possible ablation. His electrocardiograms demonstrated

an irregular narrow complex tachycardia with a single dominant P-wave morphology that was positive in V₁ and negative in the inferior leads, and a relatively fixed PR interval of 130 ms (Figure 1).

A baseline electrophysiological study was performed to determine the mechanism of the tachycardia. A decapolar catheter was placed in the coronary sinus (CS), a quadripolar catheter was placed in the right ventricle, and a ThermoCool SmartTouch catheter (Biosense Webster, Inc, Diamond Bar, CA) was placed in the RA. The rhythm mechanism was determined to be an irregular atrial tachycardia, which was repetitive and nearly incessant, with only brief periods of sinus rhythm. Three-dimensional electroanatomic mapping of the RA and CS using the CARTO system (Biosense Webster, Inc, Diamond Bar, CA) demonstrated earliest and nearly equal activation times recorded from the proximal CS and low right atrial septal region, which indicated a probable LA source of the arrhythmia. LA electroanatomic mapping was performed via a transseptal approach. Mapping in the anterior portion of the LA (donor LA) demonstrated an irregular but organized atrial tachycardia (similar to the RA and CS recordings) (Figure 2A). Mapping in the posterior LA (recipient LA and pulmonary veins) demonstrated high-frequency irregular atrial activity, with variable cycle length ranging between 180 and 260 ms, consistent with AF, with the highest-frequency atrial activity recorded near the right pulmonary veins (Figure 2B). Mapping along the presumed anastomotic suture line demonstrated the earliest area of conduction from the remnant to donor LA just anterior to the right inferior pulmonary vein. Radiofrequency ablation along this region terminated the AF and restored sinus rhythm in both the remnant and donor atria. After restoration of sinus rhythm, donor-to-recipient atrial conduction was still present (Figure 3A). Mapping of the posterior LA wall was performed using a 20-pole circular catheter (Lasso NAV catheter, Biosense Webster, Inc, Diamond Bar, CA) to identify the sites of conduction breakthrough between the donor and recipient LA. The earliest sites of conduction breakthrough were along the area just inferior-posterior to the right inferior pulmonary vein (Figure 3B). Radiofrequency ablation at this region resulted in complete isolation (entrance and exit block) of the recipient LA (Figure 3C). There were no complications and the total procedure, electroanatomic mapping, and ablation

KEYWORDS Atrial fibrillation; Atrioatrial conduction; Heart transplantation; Radiofrequency ablation; Recipient left atrium (Heart Rhythm Case Reports 2017;3:604–607)

Address reprint requests and correspondence: Dr Auroa Badin, Department of Cardiac Electrophysiology, The Ohio State University, 452 W 10th Ave, Columbus, OH 43210. E-mail address: Auroa.badin@osumc.edu.

KEY TEACHING POINTS

- Atrial fibrillation can rarely occur in postorthotopic heart transplantation in the remnant left atrium.
- Recipient-to-donor atrial conduction is necessary for clinical manifestation and maintenance of atrial fibrillation in those patients.
- Ablation of recipient-to-donor atrial conduction can be sufficient to terminate atrial fibrillation by effectively reisolating the recipient atrium.

durations were 3 hours and 20 minutes, 2 hours and 35 minutes, and 33 minutes, respectively. At discharge, sotalol was discontinued and warfarin continued.

Discussion

The most common atrial arrhythmias after heart transplantation are cavotricuspid isthmus–dependent flutter and focal atrial tachycardia originating in the donor atria.^{1,3,4,6} AF after heart transplantation has been described mainly in the early postoperative period.⁷ Late-onset AF in stable OHT patients is very rare and has usually been described in the setting of rejection or vasculopathy.^{1,2} The lack of AF in OHT patients has been primarily attributed to the fact that these patients effectively have a posterior wall and pulmonary vein isolation owing to the surgical technique used, which anastomoses the cuff of LA tissue surrounding the pulmonary veins of the recipient to the donor LA.⁸ In

addition, there is a complete autonomic denervation of the donor heart, which may mitigate the autonomic factors that are thought to play a role in pathogenesis of AF.⁹

Prior reports of late-onset AF after OHT not associated with rejection or vasculopathy were difficult to find. In the 1 case report we did locate, no electrophysiological evaluation was performed to determine the origin of the fibrillatory activity.¹⁰ In our case the patient had a diagnosis of AF and presented back with a repetitive irregular tachycardia, which appeared initially to be owing to an organized irregular focal atrial tachycardia. It was not until more extensive LA mapping was performed that we demonstrated that the arrhythmia was attributable to AF from the recipient LA with conduction into donor atria. To our knowledge, this is the first reported case of a late post-OHT AF originating from the recipient LA. The relatively organized atrial activity in the donor atrium and the uniform P-wave morphology can best be explained by a limited area of conduction breakthrough from the recipient to donor atrium. The irregularity of the rhythm can be explained by both the irregularity of the AF and the variable conduction across the anastomosis from the recipient to donor atrium. Atrioatrial conduction late after heart transplantation is well described and is estimated to be present in 10% of patients based on follow-up electrocardiogram analysis.¹¹ The proposed mechanisms of electrical reconnection are thought to be attributable to either electrotonic transmission, owing to ionic currents inducing depolarization in nearby excitable tissue across an intervening region of impaired conductivity without actual propagation of an action potential,¹² or the growth of excitable myocardium across the anastomosis line, allowing direct conduction of cardiac action potentials. We speculate that the second mechanism is more likely in our case, given the evidence of

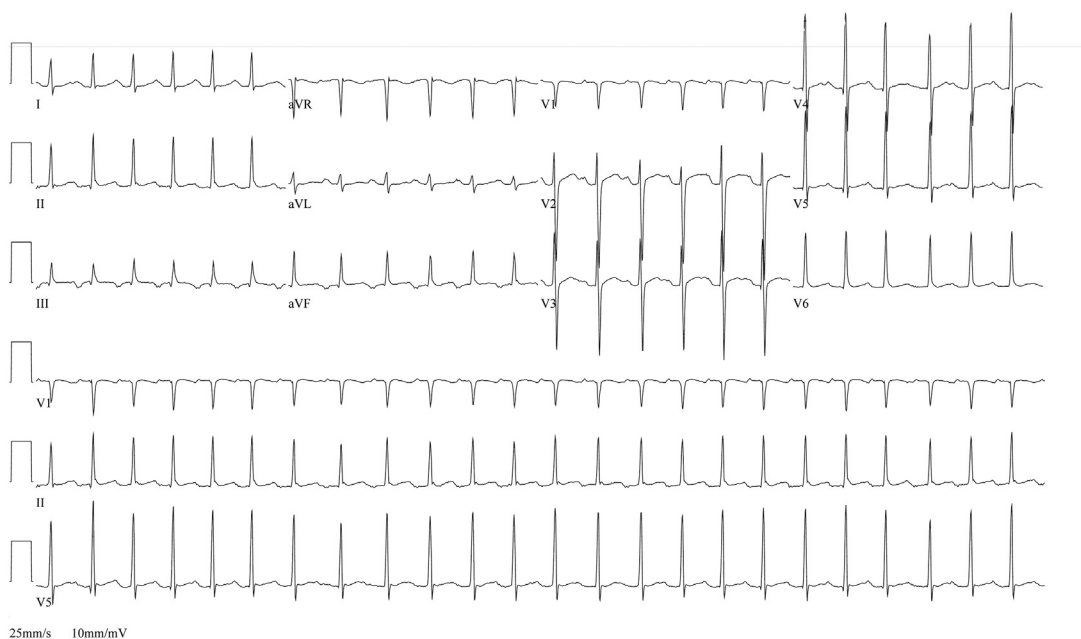

Figure 1 Electrocardiogram showing irregular narrow complex tachycardia with variable rate of 130–150 beats per minute with a single dominant P-wave morphology (positive in lead V₁ and negative in leads II, III, and aVF) with a relatively fixed PR interval of 130 ms.

Download English Version:

<https://daneshyari.com/en/article/8660564>

Download Persian Version:

<https://daneshyari.com/article/8660564>

[Daneshyari.com](https://daneshyari.com)