

# Accepted Manuscript

“Right coronary artery wall edema provoked by cavo-tricuspid isthmus radiofrequency ablation”

Takuro Nishimura, MD, Masahiko Goya, MD, Shinya Shiohira, MD, Takakatsu Yoshitake, MD, Yasuhiro Shirai, MD, Shingo Maeda, MD, Takeshi Sasaki, MD, Mihoko Kawabata, MD, Tetsuo Sasano, MD, Kenzo Hirao, MD

PII: S2214-0271(17)30133-1

DOI: [10.1016/j.hrcr.2017.07.010](https://doi.org/10.1016/j.hrcr.2017.07.010)

Reference: HRCR 407

To appear in: *HeartRhythm Case Reports*

Received Date: 9 April 2017

Revised Date: 29 June 2017

Accepted Date: 8 July 2017

Please cite this article as: Nishimura T, Goya M, Shiohira S, Yoshitake T, Shirai Y, Maeda S, Sasaki T, Kawabata M, Sasano T, Hirao K, “Right coronary artery wall edema provoked by cavo-tricuspid isthmus radiofrequency ablation”, *HeartRhythm Case Reports* (2017), doi: 10.1016/j.hrcr.2017.07.010.

This is a PDF file of an unedited manuscript that has been accepted for publication. As a service to our customers we are providing this early version of the manuscript. The manuscript will undergo copyediting, typesetting, and review of the resulting proof before it is published in its final form. Please note that during the production process errors may be discovered which could affect the content, and all legal disclaimers that apply to the journal pertain.



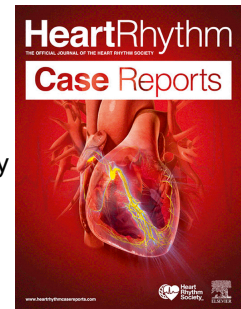

**“Right coronary artery wall edema provoked by cavo-tricuspid isthmus  
radiofrequency ablation”**

**Short title:** “Coronary artery edema by radiofrequency ablation”

Takuro Nishimura, MD, Masahiko Goya, MD, Shinya Shiohira, MD, Takakatsu  
Yoshitake, MD, Yasuhiro Shirai, MD, Shingo Maeda, MD, Takeshi Sasaki, MD, Mihoko  
Kawabata, MD, Tetsuo Sasano, MD, Kenzo Hirao, MD

**Author Affiliation:**

Heart Rhythm Center, Tokyo Medical and Dental University

**Address for Correspondence:** Takuro Nishimura, MD;

Tokyo Medical and Dental University;

1-5-45 Yushima Bunkyo-ku Tokyo

Japan

Phone: +81-(0)3-3813-6111

E-mail: takhighstepping326@yahoo.co.jp

**Key words:** common atrial flutter, cavo-tricuspid isthmus, catheter ablation, coronary  
artery stenosis, optical frequency-domain imaging

**Disclosures:** The authors report no relevant conflicts of interest.

**Word count:** 1218 words

Download English Version:

<https://daneshyari.com/en/article/8660627>

Download Persian Version:

<https://daneshyari.com/article/8660627>

[Daneshyari.com](https://daneshyari.com)