# Accepted Manuscript

Pulmonary vein isolation for paroxysmal atrial fibrillation in a patient with stand-alone unroofed coronary sinus

Masaki Tsuji, MD, Ken Kato, MD, Hiroyuki Tanaka, MD, PhD, Tamotsu Tejima, MD, PhD



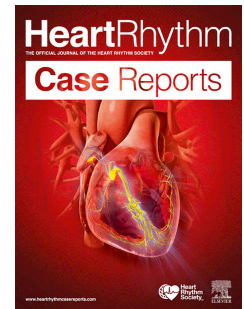

PII: S2214-0271(17)30027-1

DOI: [10.1016/j.hrcr.2017.02.002](https://doi.org/10.1016/j.hrcr.2017.02.002)

Reference: HRCR 343

To appear in: *HeartRhythm Case Reports*

Received Date: 31 August 2016

Revised Date: 15 January 2017

Accepted Date: 6 February 2017

Please cite this article as: Tsuji M, Kato K, Tanaka H, Tejima T, Pulmonary vein isolation for paroxysmal atrial fibrillation in a patient with stand-alone unroofed coronary sinus, *HeartRhythm Case Reports* (2017), doi: 10.1016/j.hrcr.2017.02.002.

This is a PDF file of an unedited manuscript that has been accepted for publication. As a service to our customers we are providing this early version of the manuscript. The manuscript will undergo copyediting, typesetting, and review of the resulting proof before it is published in its final form. Please note that during the production process errors may be discovered which could affect the content, and all legal disclaimers that apply to the journal pertain.

Case Report

**Pulmonary vein isolation for paroxysmal atrial fibrillation in a patient with stand-alone unroofed coronary sinus**

**Short title:** Pulmonary vein isolation and unroofed coronary sinus

Masaki Tsuji, MD, Ken Kato, MD, Hiroyuki Tanaka, MD, PhD, Tamotsu Tejima, MD, PhD

Department of Cardiology, Tokyo Metropolitan Tama Medical Center, 2-8-29 Musashidai,

Fuchu, Tokyo 183-8524, Japan

**Conflict of interest:** All authors have no conflicts of interest to declare.

**Corresponding author:**

Ken Kato, MD

Department of Cardiology, Tokyo Metropolitan Tama Medical Center, 2-8-29 Musashidai,

Fuchu, Tokyo 183-8524, Japan

Tel.: +81-42-323-5111; fax: +81-42-312-9197

E-mail: [95026kk@jichi.ac.jp](mailto:95026kk@jichi.ac.jp)

**Word count:** 1472 words

Download English Version:

<https://daneshyari.com/en/article/8660666>

Download Persian Version:

<https://daneshyari.com/article/8660666>

[Daneshyari.com](https://daneshyari.com)