JACC: CARDIOVASCULAR IMAGING
VOL. 11, NO. 1, 2018

ISSN 1936-878X/$36.00
PUBLISHED BY ELSEVIER
https://doi.org/10.1016/j.jcmg.2017.06.024

EDITORIAL COMMENT

Extracellular Volume in Dilated Cardiomyopathy

Interstitial Fibrosis and More?*

Eloisa Arbustini, MD,[a] Valentina Favalli, PhD,[a] Nupoor Narula, MD[a,b]

EXTRACELLULAR VOLUME IS EXPANDABLE

In the myocardium, the extracellular volume (ECV) corresponds with the extracellular matrix normally occupied by a tiny network of collagen fibers, sparse cells (mainly fibroblasts), and intramural vessels including capillaries (with a 1:1 myocyte ratio) and arteriolar, venular, and lymphatic vessels (comprised by smooth muscle cells, endothelial cells, and pericytes). Sparse mast cells and macrophages are usually localized around vessels (1). Any condition that modifies the composition of the extramyocyte spaces should modify the relative amount of volume. The quantitative assessment of ECV by cardiac magnetic resonance (CMR) is mainly intended to be a measure of "extramyocyte" volume. The ECV is obtained from changes in the T1 longitudinal relaxation rate before and after administration of the contrast medium (2). The extramyocyte volume expands due to the presence of inflammatory cells and edema in myocarditis (3,4) (**Figure 1A**), whereas the extracellular volume expands due, for example, to interstitial deposition of fibrillar proteins in cardiac amyloidosis (5) (**Figure 1B**). In nonamyloid and noninflammatory myocardial diseases, that is, the cardiomyopathies, among others, the ECV expands due to interstitial fibrosis that characterizes the left ventricular (LV) remodeling processes (6) (**Figures 1C to 1D**). The possibility of imaging the ECV in vivo provides important information about LV remodeling (7–9). The detection of myocardial fibrosis is gaining clinical relevance for its proarrhythmogenic role, particularly in cardiomyopathies.

INTERSTITIAL FIBROSIS IS COMMON IN NONISCHEMIC DILATED CARDIOMYOPATHY

Interstitial (or reactive) fibrosis without manifest loss of myocytes is a common finding in nonischemic dilated cardiomyopathy (DCM) (10). The pattern of distribution of interstitial fibrosis varies from case to case. Specifically, it can surround individual myocytes or bundles of myocytes; it may have a focal, perivascular, or diffuse distribution; or it can predominantly be localized in the subendocardial, subepicardial, or mid myocardial layers of the ventricular myocardium. The topography of the nonreplacement, interstitial myocardial fibrosis does not produce similar or identical patterns (as commonly observed in ischemic myopathy) and each heart with DCM might demonstrate a unique distribution pattern. Furthermore, interstitial fibrosis can be dense or loose. In the former, the collagen fibers are compact, whereas loose collagen fibers seem to be dissociated from each other in a noncompact fashion. Granulation tissue, with angioneogenesis and loose cellular fibrosis, usually follows necrotizing myocardial insults, such as acute myocarditis. Beyond causes and pathogenetic mechanisms that can explain the interstitial fibrosis, the effect is the structural, and therefore electrical, isolation of single myocytes or groups/bundles of myocytes. The "structural" separation of myocytes may constitute the substrate for electrical activity, as it promotes reentry circuits, thereby exerting an arrhythmogenic effect (11).

IN VIVO CORRELATION OF PATHOLOGY AND IMAGING: LIMITATIONS AND CONTRIBUTIONS

The pathological in vivo study of interstitial fibrosis in DCM may be limited to the subendocardial layers in

*Editorials published in *JACC: Cardiovascular Imaging* reflect the views of the authors and do not necessarily represent the views of *JACC: Cardiovascular Imaging* or the American College of Cardiology.

From the [a]Centre for Inherited Cardiovascular Diseases, IRCCS Foundation, University Hospital Policlinico San Matteo, Pavia, Italy; and the [b]Icahn School of Medicine at Mount Sinai, New York, New York. The authors have reported that they have no relationships relevant to the contents of this paper to disclose.

FIGURE 1 **The Extramyocyte Volume**

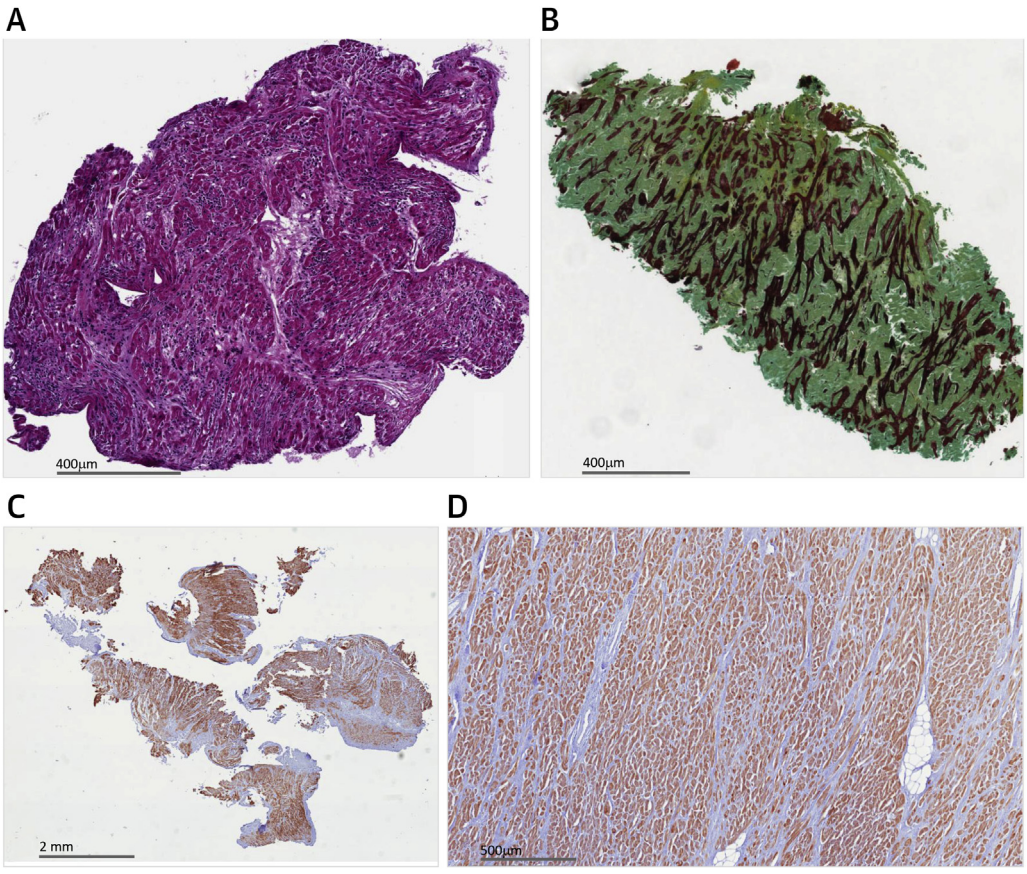

Extramyocyte volume (EMV) expansion by **(A)** myocarditis, **(B)** cardiac amyloid deposition, **(C and D)** interstitial reactive fibrosis in endomyocardial biopsies (EMB) versus mid-left ventricular (LV) wall in hearts excised at transplantation. **(A)** EMB (hematoxylin eosin stain). Acute myocarditis. The interstitial space is infiltrated by lymphocytes. **(B)** EMB: Wild-type transthyretin cardiac amyloidosis. The EMV is largely occupied by amyloid deposits (depicted in **green** in Movat pentachrome stain). **(C)** Dilated cardiomyopathy: EMB. Antitroponin I immunostain **(brown)**; interstitial fibrosis **(light blue)**. **(D)** Sample from the LV (same case as in **C**) from the heart excised at transplantation. Low magnification view of the mid-ventricle. The fibrosis in the EMB (in **C**) looks quantitatively similar to that of the mid-portion of the LV, in which small spots of adipose tissue are also present.

endomyocardial biopsies (EMB), cover the entire ventricular myocardial walls in hearts removed during cardiac transplantation, and involve the apices of the LV in patients who receive ventricular assist device systems (12) and hearts excised at transplantation after ventricular assist device implantation (13). Each of these conditions has limitations for pathological correlation with in vivo imaging studies. In EMB, the pathological information is limited to a few millimeters of subendocardial cardiac tissue and can be influenced by procedure-related tissue distortion. Specifically, contraction bands induced by the sampling can dislocate intracellular organelles and modify the structural relationships between myocytes and extracellular matrix. If the EMB is performed in the right ventricle, pathological data do not necessarily provide information regarding the LV. The hearts removed for transplantation show the end-stage phenotype of the DCM and, as interstitial fibrosis is dynamic, correlation may be limited by the interval between the last imaging and harvesting of hearts at transplantation. The LV apex samples removed during ventricular assist device implantation provide information on only a portion of the left ventricle (12). Overall, the comparative pathology-imaging studies might not provide sameness of data, but can provide evidence of correlation between fibrosis observed at pathology and fibrosis diagnosed with imaging.