Accepted Manuscript

Sinus tachycardia presenting as a wide and narrow complex tachyarrhythmia: What is the "link"?

Chenni S. Sriram, FHRS, Mario D. Gonzalez, FHRS

PII: S0022-0736(17)30454-5

DOI: doi:10.1016/j.jelectrocard.2018.02.005

Reference: YJELC 52573

To appear in:

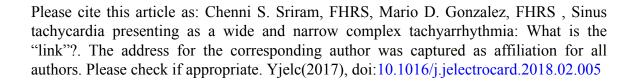

This is a PDF file of an unedited manuscript that has been accepted for publication. As a service to our customers we are providing this early version of the manuscript. The manuscript will undergo copyediting, typesetting, and review of the resulting proof before it is published in its final form. Please note that during the production process errors may be discovered which could affect the content, and all legal disclaimers that apply to the journal pertain.



ACCEPTED MANUSCRIPT

Sinus tachycardia presenting as a wide and narrow complex tachyarrhythmia: What is the 'link'?', ††

Chenni S Sriram, MD, FHRS,* Mario D Gonzalez, MD, PhD, FHRS**

*Division of Pediatric Cardiology/Electrophysiology, Children's Hospital of Michigan,

Detroit, MI, USA

**Division of Cardiology/Electrophysiology, Hershey Medical Center, Penn State

University School of Medicine, Hershey, PA

[†]Conflict of interest: The authors declare that they have no conflict of interest

††Funding: None

*Corresponding author:

Chenni S Sriram, MD, FAAP, FHRS

Division of Pediatric Cardiology/Electrophysiology,

Assistant Professor, The Carman and Ann Adams Department of Pediatrics,

Wayne State University School of Medicine,

Children's Hospital of Michigan, Detroit Medical Center,

3901 Beaubien Blvd., Detroit, MI 48201-2119, USA

Phone: 313-745-5481

Fax: 313-993-0894

Email: csriram@dmc.org

Download English Version:

https://daneshyari.com/en/article/8668861

Download Persian Version:

https://daneshyari.com/article/8668861

Daneshyari.com