Accepted Manuscript

Diagnosing Spontaneous Coronary Artery Dissection in Women: A Call for Early Coronary Angiography

Jane A. Leopold

PII: S1050-1738(18)30032-X DOI: 10.1016/j.tcm.2018.02.009

Reference: TCM 6502

To appear in: Trends in Cardiovascular Medicine

Received date: 21 February 2018 Accepted date: 21 February 2018

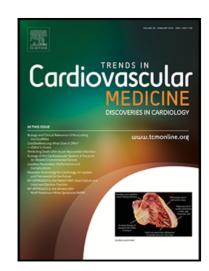

Please cite this article as: Jane A. Leopold , Diagnosing Spontaneous Coronary Artery Dissection in Women: A Call for Early Coronary Angiography, *Trends in Cardiovascular Medicine* (2018), doi: 10.1016/j.tcm.2018.02.009

This is a PDF file of an unedited manuscript that has been accepted for publication. As a service to our customers we are providing this early version of the manuscript. The manuscript will undergo copyediting, typesetting, and review of the resulting proof before it is published in its final form. Please note that during the production process errors may be discovered which could affect the content, and all legal disclaimers that apply to the journal pertain.

ACCEPTED MANUSCRIPT

Diagnosing Spontaneous Coronary Artery Dissection in Women:

A Call for Early Coronary Angiography

Jane A. Leopold, MD

Brigham and Women's Hospital, Harvard Medical School

Boston, MA

ACKNOWLEDGEMENTS:

This work was supported by NIH/NHLBI U01 125215

DISCLOSURES:

None

Word count: 1,511

Key Words: coronary angiography, spontaneous coronary artery dissection, women

Corresponding Author:

Jane A. Leopold, M.D.

Brigham and Women's Hospital, Division of Cardiovascular Medicine

77 Avenue Louis Pasteur, NRB0630K

Boston, MA 02115

Phone: 617-525-4846

Fax: 617-525-4830

Email: jleopold@bwh.harvard.edu

Download English Version:

https://daneshyari.com/en/article/8679775

Download Persian Version:

https://daneshyari.com/article/8679775

<u>Daneshyari.com</u>