Accepted Manuscript

Title: Management of Leptomeningeal Metastasis in Breast Cancer

Authors: Hazem I. Assi, Tala Mahmoud, Fadi S. Saadeh, Haidar El Darsa



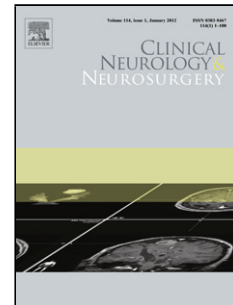

PII: S0303-8467(18)30267-1
DOI: <https://doi.org/10.1016/j.clineuro.2018.07.001>
Reference: CLINEU 5090

To appear in: *Clinical Neurology and Neurosurgery*

Received date: 23-4-2018
Revised date: 22-6-2018
Accepted date: 1-7-2018

Please cite this article as: Assi HI, Mahmoud T, Saadeh FS, El Darsa H, Management of Leptomeningeal Metastasis in Breast Cancer, *Clinical Neurology and Neurosurgery* (2018), <https://doi.org/10.1016/j.clineuro.2018.07.001>

This is a PDF file of an unedited manuscript that has been accepted for publication. As a service to our customers we are providing this early version of the manuscript. The manuscript will undergo copyediting, typesetting, and review of the resulting proof before it is published in its final form. Please note that during the production process errors may be discovered which could affect the content, and all legal disclaimers that apply to the journal pertain.

Management of Leptomeningeal Metastasis in Breast Cancer

Hazem I Assi*, Tala Mahmoud, Fadi S Saadeh, Haidar El Darsa

Author Affiliations

Hazem I. Assi, MD

Assistant Professor of Clinical Medicine, Department of Internal Medicine, Naef K. Basile Cancer Institute, American University of Beirut Medical Center.

Email: ha157@aub.edu.lb; Telephone: +961 1 350 000; Fax: +961 1 351 706

Tala Mahmoud, BS

Faculty of Medicine, University of Balamand.

Email: tala.f.mahmoud@gmail.com

Fadi S. Saadeh, MD

Faculty of Medicine, American University of Beirut.

Email: fss14@mail.aub.edu

Haidar El Darsa, MD

Department of Internal Medicine, Naef K. Basile Cancer Institute, American University of Beirut Medical Center.

Email: he53@mail.aub.edu

Highlights:

- Leptomeningeal metastasis is increasing amongst cancer patients.
- LM in BC patients increasing due to increased survival and poor BBB penetration.
- CSF cytology diagnoses LM, reinforced by MRI.
- Treatments include radiotherapy, surgery, IT and systemic drug administration.

Download English Version:

<https://daneshyari.com/en/article/8681644>

Download Persian Version:

<https://daneshyari.com/article/8681644>

[Daneshyari.com](https://daneshyari.com)