Accepted Manuscript

Title: Diagnostic Values of ProSet Magnetic Resonance Coronal Source Imaging for Detecting Symptomatic Lesion in Multiple Lumbar Foraminal Stenosis

Author: So Hee Park Ikchan Jeon Sang Woo Kim



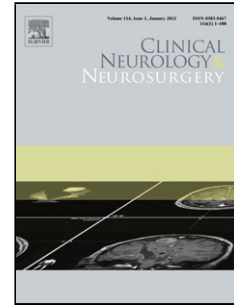

PII: S0303-8467(16)30341-9
DOI: <http://dx.doi.org/doi:10.1016/j.clineuro.2016.09.010>
Reference: CLINEU 4521

To appear in: *Clinical Neurology and Neurosurgery*

Received date: 7-8-2016
Revised date: 16-9-2016
Accepted date: 18-9-2016

Please cite this article as: Park So Hee, Jeon Ikchan, Kim Sang Woo. Diagnostic Values of ProSet Magnetic Resonance Coronal Source Imaging for Detecting Symptomatic Lesion in Multiple Lumbar Foraminal Stenosis. *Clinical Neurology and Neurosurgery* <http://dx.doi.org/10.1016/j.clineuro.2016.09.010>

This is a PDF file of an unedited manuscript that has been accepted for publication. As a service to our customers we are providing this early version of the manuscript. The manuscript will undergo copyediting, typesetting, and review of the resulting proof before it is published in its final form. Please note that during the production process errors may be discovered which could affect the content, and all legal disclaimers that apply to the journal pertain.

Diagnostic Values of ProSet Magnetic Resonance Coronal Source Imaging for Detecting Symptomatic Lesion in Multiple Lumbar Foraminal Stenosis

So Hee Park, MD, Ikchan Jeon, MD, Sang Woo Kim, MD

Affiliations: Department of Neurosurgery, College of Medicine, Yeungnam University, Daegu,
Republic of Korea

Correspondence:

Sang Woo Kim, MD

Address: Department of Neurosurgery Yeungnam University College of Medicine

170, Hyeonchung street, Nam-Gu, Daegu, Republic of Korea, 42415

Phone: + 82-53-620-3790

Fax: + 82-53-620-3770

E-mail: sw902@ynu.ac.kr

Highlights

- Limitations for exact diagnosis of symptomatic lumbar foraminal stenosis with conventional methods.
- Usefulness of ProSet MR coronal source imaging in multi-level foraminal stenosis.
- Nerve swelling (NS) is more susceptible than root course abnormality (RCA) in radiculopathy.

Download English Version:

<https://daneshyari.com/en/article/8682089>

Download Persian Version:

<https://daneshyari.com/article/8682089>

[Daneshyari.com](https://daneshyari.com)