Accepted Manuscript

Intractable epilepsy associated with angiographic obliteration of a medial temporal arteriovenous malformation following stereotactic radiosurgery

Naoki Maehara, Takato Morioka, Toshiyuki Amano, Satoshi O. Suzuki, Masaaki Yamamoto, Sei Haga



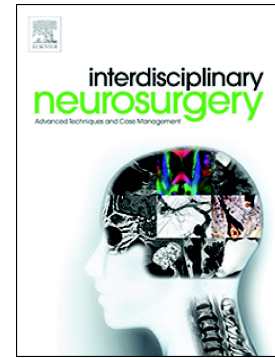

PII: S2214-7519(18)30074-4
DOI: doi:[10.1016/j.inat.2018.07.004](https://doi.org/10.1016/j.inat.2018.07.004)
Reference: INAT 342

To appear in: *Interdisciplinary Neurosurgery: Advanced Techniques and Case Management*

Received date: 19 March 2018
Revised date: 29 May 2018
Accepted date: 1 July 2018

Please cite this article as: Naoki Maehara, Takato Morioka, Toshiyuki Amano, Satoshi O. Suzuki, Masaaki Yamamoto, Sei Haga, Intractable epilepsy associated with angiographic obliteration of a medial temporal arteriovenous malformation following stereotactic radiosurgery. *Inat* (2018), doi:[10.1016/j.inat.2018.07.004](https://doi.org/10.1016/j.inat.2018.07.004)

This is a PDF file of an unedited manuscript that has been accepted for publication. As a service to our customers we are providing this early version of the manuscript. The manuscript will undergo copyediting, typesetting, and review of the resulting proof before it is published in its final form. Please note that during the production process errors may be discovered which could affect the content, and all legal disclaimers that apply to the journal pertain.

**Intractable Epilepsy Associated with Angiographic Obliteration of a Medial
Temporal Arteriovenous Malformation Following Stereotactic Radiosurgery**

Naoki Maehara¹, Takato Morioka², Toshiyuki Amano¹, Satoshi O Suzuki³,

Masaaki Yamamoto⁴, Sei Haga¹

¹Department of Neurosurgery, Kyushu Rosai Hospital, Kitakyushu, Japan

²Department of Neurosurgery, Fukuoka Children's Hospital, Fukuoka, Japan

³Department of Neuropathology, Graduate School of Medical Sciences, Kyushu

University, Fukuoka, Japan

⁴Katsuta Hospital Mito GammaHouse, Hitachi-Naka, Japan

Running title: Intractable epilepsy of AVM with stereotactic Radiosurgery

Corresponding author: Sei Haga

Department of Neurosurgery, Kyushu Rosai Hospital, 1-1 Sonekitamachi, Kokura Minami-ku,

Kitakyushu, Fukuoka Prefecture 800-0296, Japan

Phone: +81-93-471-1121; Fax: +81-93-473-0627; E-mail:

sei.haga@gmail.com

Download English Version:

<https://daneshyari.com/en/article/8684836>

Download Persian Version:

<https://daneshyari.com/article/8684836>

[Daneshyari.com](https://daneshyari.com)