## Accepted Manuscript

Characteristics and surgical outcomes of tuberculous meningitis and of tuberculous spondylitis in pediatric patients at Dr. Hasan Sadikin Hospital, Bandung: A single center experience

Ahmad Faried, Ahmad Ramdan, Muhammad Z. Arifin, Heda M. Nataprawira



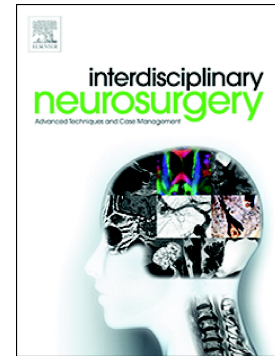

PII: S2214-7519(17)30128-7  
DOI: doi:[10.1016/j.inat.2017.09.008](https://doi.org/10.1016/j.inat.2017.09.008)  
Reference: INAT 255

To appear in: *Interdisciplinary Neurosurgery: Advanced Techniques and Case Management*

Received date: 12 June 2017  
Revised date: 3 September 2017  
Accepted date: 17 September 2017

Please cite this article as: Ahmad Faried, Ahmad Ramdan, Muhammad Z. Arifin, Heda M. Nataprawira , Characteristics and surgical outcomes of tuberculous meningitis and of tuberculous spondylitis in pediatric patients at Dr. Hasan Sadikin Hospital, Bandung: A single center experience. The address for the corresponding author was captured as affiliation for all authors. Please check if appropriate. *Inat*(2017), doi:[10.1016/j.inat.2017.09.008](https://doi.org/10.1016/j.inat.2017.09.008)

This is a PDF file of an unedited manuscript that has been accepted for publication. As a service to our customers we are providing this early version of the manuscript. The manuscript will undergo copyediting, typesetting, and review of the resulting proof before it is published in its final form. Please note that during the production process errors may be discovered which could affect the content, and all legal disclaimers that apply to the journal pertain.

Title Page:

Manuscript title:

**Characteristics and Surgical Outcomes of Tuberculous Meningitis and of Tuberculous Spondylitis in Pediatric Patients at Dr. Hasan Sadikin Hospital, Bandung: A Single Centre Experience**

Running title:

Characteristics and Surgical Outcomes of Tuberculous Meningitis and of Tuberculous Spondylitis in Children in Bandung

Authors: Ahmad Faried<sup>1\*</sup>, Ahmad Ramdan<sup>2</sup>, Muhammad Z. Arifin<sup>1</sup>, Heda M. Nataprawira<sup>3</sup>

Authors Affiliation:

<sup>1</sup>Department of Neurosurgery; <sup>2</sup>Department of Orthopedics and Traumatology; <sup>3</sup>Department of Child Health, Faculty of Medicine, Universitas Padjadjaran–Dr. Hasan Sadikin Hospital, Bandung, Indonesia, West Java, Indonesia

\*All correspondence to: Ahmad Faried, MD., PhD

Department of Neurosurgery, Faculty of Medicine, Universitas Padjadjaran–Dr. Hasan Sadikin Hospital, Jl. Pasteur No. 38, Bandung 40161, West Java, Indonesia. E-mail: faried.fkup@gmail.com

Authors' email address

Ahmad Faried : faried.fkup@gmail.com

Ahmad Ramdan : ahmadramdan98@yahoo.com

MuhammadZ. Arifin : zafrullah.mz@gmail.com

Heda M. Nataprawira : [heda\\_1155@yahoo.com](mailto:heda_1155@yahoo.com)

Authors' contributions

All authors had examined, treated, observed and followed up the patients. All authors participated in writing the manuscript, had read and approved of the final manuscript.

Download English Version:

<https://daneshyari.com/en/article/8684935>

Download Persian Version:

<https://daneshyari.com/article/8684935>

[Daneshyari.com](https://daneshyari.com)