Manual segmentation of the fornix, fimbria, and alveus on high-resolution 3T MRI: Application via fully-automated mapping of the human memory circuit white and grey matter in healthy and pathological aging

Robert S.C. Amaral, Min Tae M. Park, Gabriel A. Devenyi, Vivian Lynn, Jon Pipitone, Julie Winterburn, Sofia Chavez, Mark Schira, Nancy Lobaugh, Aristotle N. Voineskos, Jens C. Pruessner, M. Mallar Chakravarty

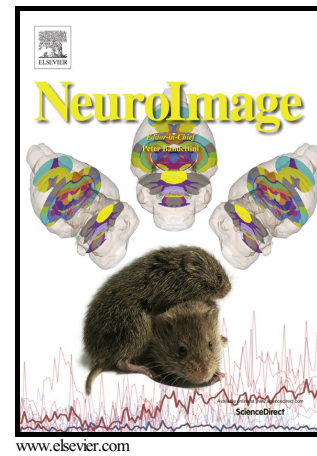

PII: S1053-8119(16)30581-X
DOI: http://dx.doi.org/10.1016/j.neuroimage.2016.10.027
Reference: YNIMG13524

To appear in: *NeuroImage*

Received date: 7 April 2016
Revised date: 14 October 2016
Accepted date: 17 October 2016

Cite this article as: Robert S.C. Amaral, Min Tae M. Park, Gabriel A. Devenyi, Vivian Lynn, Jon Pipitone, Julie Winterburn, Sofia Chavez, Mark Schira, Nancy Lobaugh, Aristotle N. Voineskos, Jens C. Pruessner and M. Mallar Chakravarty, Manual segmentation of the fornix, fimbria, and alveus on high-resolution 3T MRI: Application via fully-automated mapping of the human memory circuit white and grey matter in healthy and pathological aging, *NeuroImage* http://dx.doi.org/10.1016/j.neuroimage.2016.10.027

SUBMISSION TO: *NEUROIMAGE* special issue, *Brain Segmentation and Parcellation*

Manual segmentation of the fornix, fimbria, and alveus on high-resolution 3T MRI: Application via fully-automated mapping of the human memory circuit white and grey matter in healthy and pathological aging

Robert S.C. Amaral[1,2], Min Tae M. Park[1,3], Gabriel A. Devenyi[1], Vivian Lynn[1], Jon Pipitone[4], Julie Winterburn[1,5], Sofia Chavez[6,7], Mark Schira[8,9], Nancy Lobaugh[7,10], Aristotle N. Voineskos[4,6], Jens C. Pruessner[11], M. Mallar Chakravarty[1,2,12,13], the Alzheimer's Disease Neuroimaging Initiative[*]

[1] Computational Brain Anatomy Laboratory, Cerebral Imaging Centre, Douglas Mental Health University Institute, Montreal, Canada
[2] Integrated Program in Neuroscience, McGill University, Montreal, Canada
[3] Schulich School of Medicine and Dentistry, Western University, London, Canada
[4] Kimel Family Translational Imaging-Genetics Laboratory, Campbell Family Mental Health Institute, CAMH, Toronto, Canada
[5] Institute of Biomaterials and Biomedical Engineering, University of Toronto, Canada
[6] Department of Psychiatry, University of Toronto, Toronto, Canada
[7] MRI Unit, Research Imaging Centre, Centre for Addiction and Mental Health, Toronto, Canada
[8] School of Psychology, University of Wollongong, Wollongong, NSW, Australia
[9] Neuroscience Research Australia, Sydney, NSW, Australia
[10] Division of Neurology, Department of Medicine, University of Toronto, Toronto, Canada
[11] McGill Centre for Studies in Aging, McGill University, Montreal, Canada
[12] Department of Psychiatry, McGill University, Montreal, Canada
[13] Department of Biological and Biomedical Engineering, McGill University, Montreal, Canada

Corresponding Authors: Robert S.C. Amaral & Dr. M. Mallar Chakravarty

Address: 6875 Boulevard LaSalle
Verdun, QC, Canada
H4H 1R3
TEL.: (514) 761-6131 Ext.: 4753
FAX: (514) 888-4487
EMAIL: robert.amaral@mail.mcgill.ca
mallar@cobralab.ca

Running title: Manual and automatic segmentation of the fornix, fimbria, and alveus

*Data used in preparation of this article were obtained from the Alzheimer's Disease Neuroimaging Initiative (ADNI) database (adni.loni.usc.edu). As such, the investigators within the ADNI contributed to the design and implementation of ADNI and/or provided data but did not participate in analysis or writing of this report. A complete listing of ADNI investigators can be found at: http://adni.loni.usc.edu/wp-content/uploads/how_to_apply/ADNI_Acknowledgement_List.pdf.