Accepted Manuscript

Central herniation induced by craniotomy prompting air replacement for subdural fluid collection due to cerebrospinal fluid hypovolemia: a case report

Takahide Haku, M.D., Yasushi Motoyama, M.D., Ph.D., Yoshiaki Takamura, M.D., Shuichi Yamada, M.D., Ph.D., Ichiro Nakagawa, M.D., Ph.D., Young-Su Park, M.D., Ph.D., Hiroyuki Nakase, M.D., Ph.D

PII: S1878-8750(18)31274-9

DOI: 10.1016/j.wneu.2018.06.059

Reference: WNEU 8372

To appear in: World Neurosurgery

Received Date: 1 May 2018

Revised Date: 6 June 2018

Accepted Date: 8 June 2018

Please cite this article as: Haku T, Motoyama Y, Takamura Y, Yamada S, Nakagawa I, Park Y-S, Nakase H, Central herniation induced by craniotomy prompting air replacement for subdural fluid collection due to cerebrospinal fluid hypovolemia: a case report, *World Neurosurgery* (2018), doi: 10.1016/j.wneu.2018.06.059.

This is a PDF file of an unedited manuscript that has been accepted for publication. As a service to our customers we are providing this early version of the manuscript. The manuscript will undergo copyediting, typesetting, and review of the resulting proof before it is published in its final form. Please note that during the production process errors may be discovered which could affect the content, and all legal disclaimers that apply to the journal pertain.

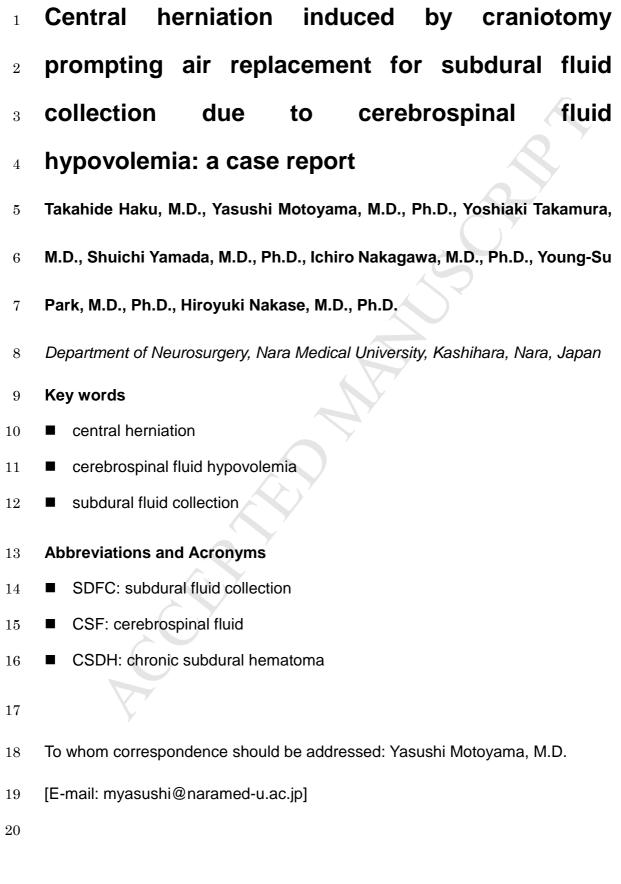

Download English Version:

https://daneshyari.com/en/article/8691319

Download Persian Version:

https://daneshyari.com/article/8691319

Daneshyari.com