Accepted Manuscript

Primary Intraosseous Lymphoplasmacyte-Rich Meningioma: A Case Report

Yubo Wang, M.D, Yinping Wang, M.D, Haiyang Xu, M.D, Yunqian Li, M.D

PII: \$1878-8750(17)31649-2

DOI: 10.1016/j.wneu.2017.09.133

Reference: WNEU 6577

To appear in: World Neurosurgery

Received Date: 5 June 2017

Revised Date: 18 September 2017 Accepted Date: 19 September 2017

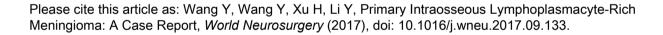

This is a PDF file of an unedited manuscript that has been accepted for publication. As a service to our customers we are providing this early version of the manuscript. The manuscript will undergo copyediting, typesetting, and review of the resulting proof before it is published in its final form. Please note that during the production process errors may be discovered which could affect the content, and all legal disclaimers that apply to the journal pertain.



ACCEPTED MANUSCRIPT

- 1 Primary Intraosseous Lymphoplasmacyte-Rich Meningioma: A Case Report
- 2 Yubo Wang¹, M.D., Yinping Wang², M.D., Haiyang Xu¹, M.D., Yunqian Li¹, M.D.
- 3 1, Department of Neurosurgery, First Hospital of Jilin University, Changchun 130021, China
- 4 2, Department of Pathology, First Hospital of Jilin University, Changchun 130021, China

5

- 6 **Corresponding author:** Dr. Yunqian Li
- 7 Address: Department of Neurosurgery, First Hospital of Jilin University, 71 Xinmin Street,
- 8 Changchun 130021, Jilin, P.R. China
- 9 **Tel:** +86-139-4318-8080
- 10 **Fax:** +86-0431-8187-5719
- 11 **E-mail:** yunqian@jlu.edu.cn

12

13

Download English Version:

https://daneshyari.com/en/article/8692147

Download Persian Version:

https://daneshyari.com/article/8692147

<u>Daneshyari.com</u>