Taiwanese Journal of Obstetrics & Gynecology 56 (2017) 677–680

Contents lists available at ScienceDirect

Taiwanese Journal of Obstetrics & Gynecology

journal homepage: www.tjog-online.com

Short Communication

Prenatal diagnosis of isochromosome 20q in a fetus with vertebral anomaly and rocker-bottom feet

Aline Receveur [a, *], Sophie Brisset [a, b], Jelena Martinovic [c], Anne Bazin [d], Laurence Lhomann [d], Claire Colmant [e], Dominique Pineau [a], Valérie Gautier [a], Lucie Tosca [a, b], Gérard Tachdjian [a, b]

[a] Service d'Histologie Embryologie Cytogénétique, Hôpitaux universitaires Paris-Sud, Site Antoine Béclère, APHP, Clamart, France
[b] Université Paris-Sud Faculté de Médecine, Le Kremlin Bicêtre, France
[c] Unité de Fœtopathologie, Hôpitaux universitaires Paris-Sud, Site Antoine Béclère, APHP, Clamart, France
[d] Laboratoire CERBA, 95066 Cergy Pontoise, France
[e] Service de Gynécologie Obstétrique, Hôpitaux universitaires Paris-Sud, Site Kremlin Bicêtre, APHP, Le Kremlin Bicêtre, France

ARTICLE INFO

Article history:
Accepted 24 May 2017

Keywords:
Chromosomal microarray analysis
Isochromosome 20q
Uncultured and cultured amniotic fluid
Fetal malformations

ABSTRACT

Objective: Isochromosome of the long arm of chromosome 20 (i(20q)) is a rare structural abnormality in prenatal diagnosis. Thirty prenatal cases of mosaic i(20q) have been reported, among which only four are associated with fetal malformations. We describe a new prenatal case of i(20q) with fetal malformations.
Materials and methods: We also observed a discrepancy between uncultured and cultured amniotic fluid cells by using conventional cytogenetic, fluorescence *in situ* hybridization and array-SNP analysis.
Results: The short arm deletion of chromosome 20 arising from the isochromosome encompassed two candidate genes *PAX1* and *JAG1* involved in cranio-facial and vertebral development.
Conclusion: The data would allow establishing a phenotype–genotype correlation. Thus, we proposed to define a recognizable syndrome combining cranio-facial dysmorphism, vertebral bodies' anomalies, feet and cerebral malformations.

Introduction

Isochromosomes are very rare chromosomal abnormalities in prenatal diagnosis; they provide the loss of one chromosome arm and the duplication of the other.

According to the literature, isochromosome 20q (i(20q)) is usually a mosaic chromosomal abnormality associated with a normal prenatal ultrasonography [1,2]. This outcome is strongly related with the discrepancy between amniocytes and lymphocyte's newborn karyotypes. Among the thirty cases previously reported, four cases had fetal malformations [3–6]. We report a new case of i(20q) associated with fetal malformations.

Materials and methods

Clinical report

A 25-year-old woman underwent amniocentesis at 25 weeks gestational age because of isolated thoracic hemivertebraes at T6-T7 detected by prenatal ultrasound. It was the second pregnancy in a nonconsanguineous and healthy couple with no family history and a healthy daughter.

Cerebral structures were normal at ultrasound examination, whereas head circumference and biparietal diameter were below 5th percentile. The bone tomodensitometry highlighted a hypoplastic vertebra T6-T7 with a defect of mediodorsal segmentation; furthermore, a suspicion of cervical vertebral block was emitted.

On the basis of ultrasound examination and bone tomodensitometry findings and the chromosomal rearrangement, the parents opted for a medical termination of pregnancy, according to French law. Autopsy showed an eutrophic female fetus with dysmorphic features including a particular trichofacial pattern with low frontal hairlines, upslanting palpebral fissures, large ears with

* Corresponding author. Service d'Histologie Embryologie Cytogénétique, Hôpitaux universitaires Paris-Sud, Hôpital Antoine Béclère, 157, rue de la porte de Trivaux, 92141 Clamart cedex, France. Fax: +33 145374920.
E-mail address: aline.receveur@aphp.fr (A. Receveur).

http://dx.doi.org/10.1016/j.tjog.2017.08.018

simply-folded helices, bilateral preauricular pits and prominent cheeks. A short neck and rocker-bottom feet were associated. X-ray confirmed the presence of hypoplastic vertebral bodies T6-T7, with staggered coronal clefts. Internal examination showed a thymus hypoplasia, a bilateral renal moderate hypoplasia and two secondary spleens. There was neither congenital heart defect nor cerebral malformation (Fig. 1A and B).

Array Single Nucleotide Polymorphism analysis (array-SNP)

Array Single Nucleotide Polymorphism (*array-SNP*) (Cytoscan HD, Affymetrix) was performed on DNA extracted from uncultured and cultured amniotic fluid cells. Molecular analysis used Affymetrix Cytoscan HD array, which contain 2.4 million markers including 200,000 SNPs (Affymetrix, Santa Clara, CA), according to the manufacturer's protocol. The results were analyzed with Cyto-B–N2.0.1.2 (r5919) software. Interpretation was based on Human Genome Build 32.3 (NCBI/hg19).

Conventional cytogenetic and FISH analysis

Conventional cytogenetic analysis was carried out on cultured amniotic fluid cells and on parental lymphocytes, using RHG and GTG banding according to standard protocol.

Fluorescence *in situ* hybridization (FISH) analysis was performed on uncultured amniotic fluid cells and on metaphases spread of cord blood, tendon, muscle and skin samples, using subtelomeric probes of each arm of chromosome 20 (20p/20q) (Vysis, Abbott Molecular, Des Plaines, IL, USA). Furthermore, it was carried out using a specific probe for the Alagille syndrome including JAG1 (20p11.2) (Amplitech, Cytocell, Cambridge, United Kingdom) on two cultured amniotic fluid cells: the first at the diagnosis and the second at the termination of pregnancy, according to protocol manufacturer.

Results

Array Single Nucleotide Polymorphism analysis

Array-SNP analysis did not detected imbalance genomic on uncultured amniotic fluid (arr[hg19] (1-22,X)x2). However, on cultured amniotic cells, in accordance with conventional cytogenetic, Array-SNP confirmed a complete duplication of the long arm of chromosome 20 which the minimal size was estimated to be 33.5 Mb, associated with the deletion of its short arm with a minimal size of 25.7 Mb. This result was in agreement with an isochromosome 20q. The 20p deletion encompassed two candidate genes: *PAX1* (OMIM 167411) and *JAG1* (OMIM 601920) (Fig. 1C).

Conventional cytogenetic and FISH analysis

Chromosomal analysis revealed a non-mosaic isochromosome 20q on 12 colonies taken from two different *in situ* cultured of the two amniotic fluids cells. Parental karyotypes were normal, suggesting a *de novo* rearrangement. From post-mortem conventional

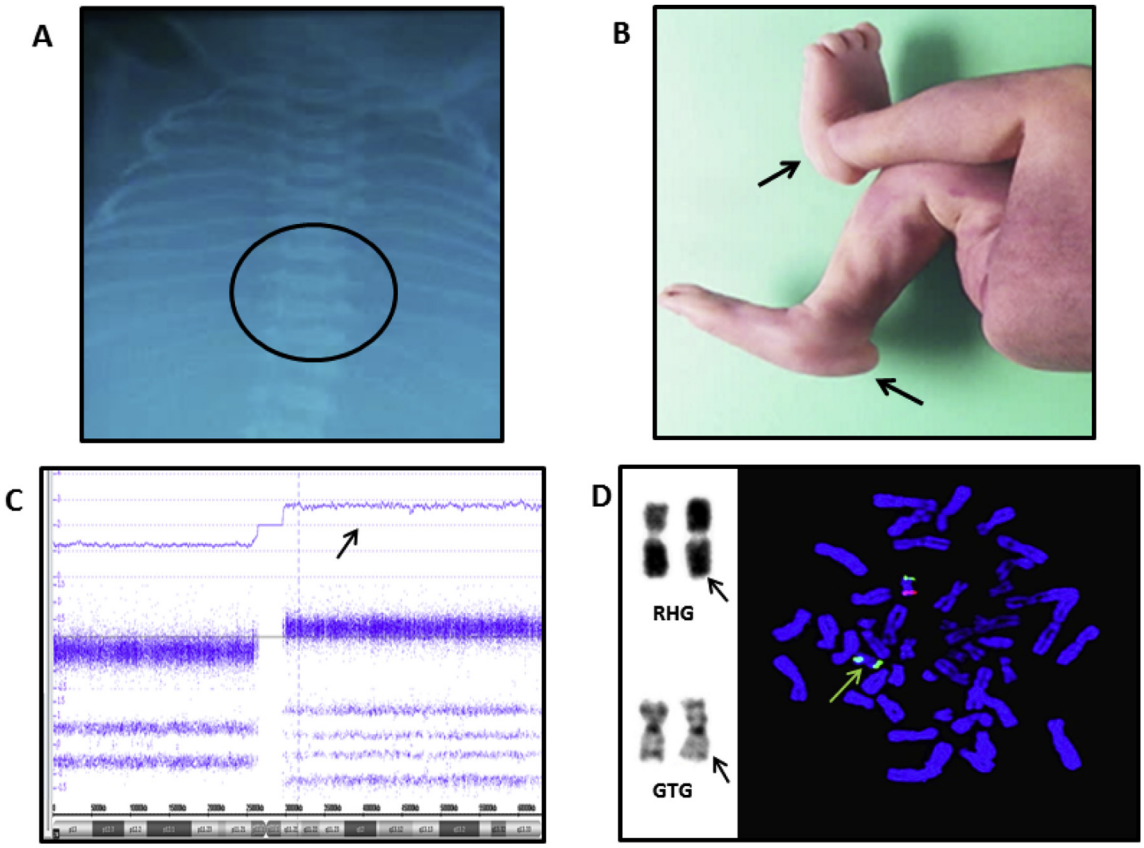

Fig. 1. A: X-ray showing hypoplastic T6-T7 vertebral bodies, with coronal clefts. B: Rocker-bottom feet. C: Array-SNP from cultured amniotic fluid show: the deletion of the short arm and the duplication of the long arm of chromosome 20 (increase of the upper line). D: Chromosome 20 in RHG and GTG banding from cultured amniotic fluid showing the isochromosome 20q. FISH analysis using Alagille probe: JAG1 (red)/20qter (green) from cultured amniotic fluid; the isochromosome 20q is revealed by two green spots. (For interpretation of the references to colour in this figure legend, the reader is referred to the web version of this article.)