Contents lists available at ScienceDirect

Arthroplasty Today

journal homepage: <http://www.orthoplastytoday.org/>

Case report

Arthroprosthetic cobaltism associated with cardiomyopathy

Ryan S. Charette, MD^{*}, Alexander L. Neuwirth, MD, Charles L. Nelson, MD

Department of Orthopaedic Surgery, University of Pennsylvania, Philadelphia, PA, USA

ARTICLE INFO

Article history:

Received 9 August 2016
 Received in revised form
 25 October 2016
 Accepted 14 November 2016
 Available online xxx

Keywords:

Metal-on-metal total hip arthroplasty
 Cobaltism
 Cardiomyopathy

ABSTRACT

Systemic cobaltism related to metal-on-metal total hip arthroplasty has been published in case reports and series with effects on the cardiac, neurologic, endocrine, and immunologic systems. This case report presents a 46-year-old male who underwent bilateral metal-on-metal total hip arthroplasty and subsequently developed cardiomyopathy requiring left ventricular assist device implantation. Intervention with bilateral revision to non-cobalt-containing implants resulted in improved cardiac function. This case report will alert clinicians to the presentation of this rare but devastating complication while also displaying improvement following revision total hip arthroplasty. It is our hope this case will aid in early recognition and intervention of this condition.

© 2016 The Authors. Published by Elsevier Inc. on behalf of The American Association of Hip and Knee Surgeons. This is an open access article under the CC BY-NC-ND license (<http://creativecommons.org/licenses/by-nc-nd/4.0/>).

Introduction

Metal-on-metal (MoM) total hip arthroplasty (THA) implants were first described more than 70 years ago and were introduced in 1966 with the McKee-Farrar prosthesis [1,2]. As improvements were made in cobalt-molybdenum alloys, their popularity increased due to benefits related to the properties of the alloy. It was thought that these implants would have reduced volumetric wear, resulting in decreased osteolysis. MoM implants also offered increased femoral head sizes allowing for improved stability [3,4]. As these implants became widely used in the mid-1990s, national registry data reported a 2- to 3-fold increase in revision rate when compared to conventional bearing surfaces [5]. Contrary to the proposed promises of MoM implants, this increase in revision rate has since been attributed to volumetric wear between the metal bearing surfaces causing release of metallic particles and ions [6]. This release of particles creates macroscopic necrosis, osteolysis, sterile joint effusions, and pseudotumors in the surrounding soft tissue [7–9].

Individuals without abnormal cobalt exposure have a serum level <0.2 ppb whereas hypercobalemia is defined as a level exceeding 1 ppb. A recent survey of 498 patients with MoM hip prostheses reported a serum cobalt >4 ppb in one-third [10]. Systemic concerns with cobalt alloy implants have been reported including cardiac dysfunction, neurologic sequelae (hand tremor, headache, cognitive decline, incoordination, depression visual disturbance, and optic nerve atrophy), thyroid dysfunction, and hematologic/immune disturbance [11–14]. The patient described in this case report had laboratory-proven hypercobalemia with new-onset cardiomyopathy following bilateral THAs, which showed improvement following the removal of the MoM implants.

Case history

The patient is a 46-year-old Caucasian male who first presented at the age of 34 with bilateral (left worse than right) hip pain due to idiopathic avascular necrosis. He underwent left hip core decompression in 2004 (Table 1). His symptoms and radiographic findings of avascular necrosis progressed, and he underwent left THA with MoM implant in August of 2005 with a Biomet 12.5 lateral offset Taperloc femoral stem, size 54-mm cup, and a plus 9-mm length, 28-mm-diameter cobalt-chrome head (ZimmerBiomet, Inc., Warsaw, IN). Stability was noted to be excellent at resolution of the case and no complications were noted. One year later, he again underwent MoM THA on the right side (Fig. 1). The patient was doing well until December of 2007 when he was admitted to the cardiology service with dyspnea on exertion and increased

One or more of the authors of this paper have disclosed potential or pertinent conflicts of interest, which may include receipt of payment, either direct or indirect, institutional support, or association with an entity in the biomedical field which may be perceived to have potential conflict of interest with this work. For full disclosure statements refer to <http://dx.doi.org/10.1016/j.artd.2016.11.005>.

^{*} Corresponding author. 3737 Market Street, 6th Floor, Philadelphia, PA 19104, USA. Tel.: (215) 605-0802.

E-mail address: ryan.charette@uphs.upenn.edu

<http://dx.doi.org/10.1016/j.artd.2016.11.005>

2352-3441/© 2016 The Authors. Published by Elsevier Inc. on behalf of The American Association of Hip and Knee Surgeons. This is an open access article under the CC BY-NC-ND license (<http://creativecommons.org/licenses/by-nc-nd/4.0/>).

Please cite this article in press as: R.S. Charette, et al., Arthroprosthetic cobaltism associated with cardiomyopathy, Arthroplasty Today (2016), <http://dx.doi.org/10.1016/j.artd.2016.11.005>



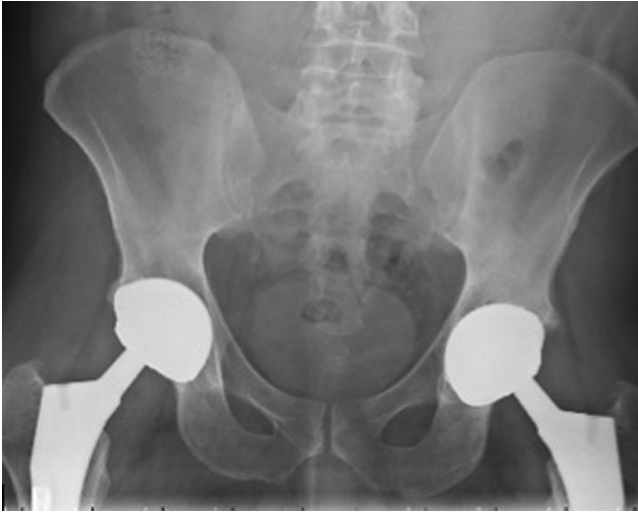

Figure 1. Anteroposterior (AP) pelvis radiograph. The patient initially presented to our clinic with bilateral metal-on-metal total hip arthroplasties.

abdominal girth. He was subsequently diagnosed with idiopathic cardiomyopathy of unknown cause with left ventricular ejection fraction (LVEF) 20% on echocardiogram. Endomyocardial biopsy failed to show myocarditis or amyloidosis. The patient's clinical function continued to deteriorate with multiple admissions secondary to congestive heart failure exacerbations. During an admission in 2013, he was evaluated for cobaltemia and found to have a level of 156 ppb (normal level <0.2 ppb). Chelation therapy was deferred at this time. He was admitted again 2 months later and underwent repeat cardiac biopsy which was negative for cobalt. Due to continued deterioration of his cardiac function (LVEF 25%–30%), the patient was identified as candidate for heart transplant vs left ventricular assist device (LVAD) implantation. The patient elected for the latter, and in May of 2013, an LVAD was implanted.

The patient presented to our clinic 1-year status after placement of his cardiac device as a referral from his cardiologist, who

suspected that his cardiac dysfunction was secondary to prolonged cobaltemia. During his first visit, he endorsed he had had continued pain in both hips, left worse than right, for the past 6 years. He had not sought intervention as he had been able to live with the pain. Upon presentation, his cobalt level was 114 ppb and LVEF 25%. The patient was determined to be a good candidate for left revision THA to ceramic head on polyethylene liner components (Fig. 2). Preoperative chromium levels were ordered; however, the patient did not return to the laboratory before surgery to obtain these laboratory values. Intraoperatively, a large pseudotumor was noted just beneath the gluteus maximus extending posteriorly toward the sciatic nerve, which was debrided back to healthy tissue. The abductors were noted to be intact. Upon dislocation of the hip and removal of the femoral head component, there was significant metallosis within the joint as well as corrosion between the head and the taper. It was noted that the acetabular component was excessively anteverted and had more than 45° of inclination. Attention was then turned to the acetabulum as there was retroacetabular osteolysis noted on preoperative radiographs. After explantation of the acetabular component, large cavitory acetabular defects and large areas of metallosis were noted. Metallic debris was curetted back to healthy bone, defects filled with bone graft, and a trabecular metal acetabular component was fixed with screws. The patient previously had a plus 9-mm head in place. This length was restored with plus 6-mm head and a plus 3.5-mm liner. The hip was noted to be stable in all standard tested positions with final components in. At 2-week follow-up, the patient was doing well with well-fixed components and his serum cobalt level had decreased to 27.2 ppb.

The following 6 months the patient had no hospitalizations and serum cobalt measurements continued to downtrend. He had no pain in his left hip at 2-month follow-up. Due to ongoing right hip pain and good result with the contralateral side, the patient decided to undergo right revision THA in September of 2014 to ceramic head with polyethylene liner (Fig. 3). Significant metallosis was noted again beneath the fascia lata and within the hip joint, although no pseudotumor was evident on this side.

During the following 18 months, the patient remained pain free and had no complications with respect to his hardware. His serum

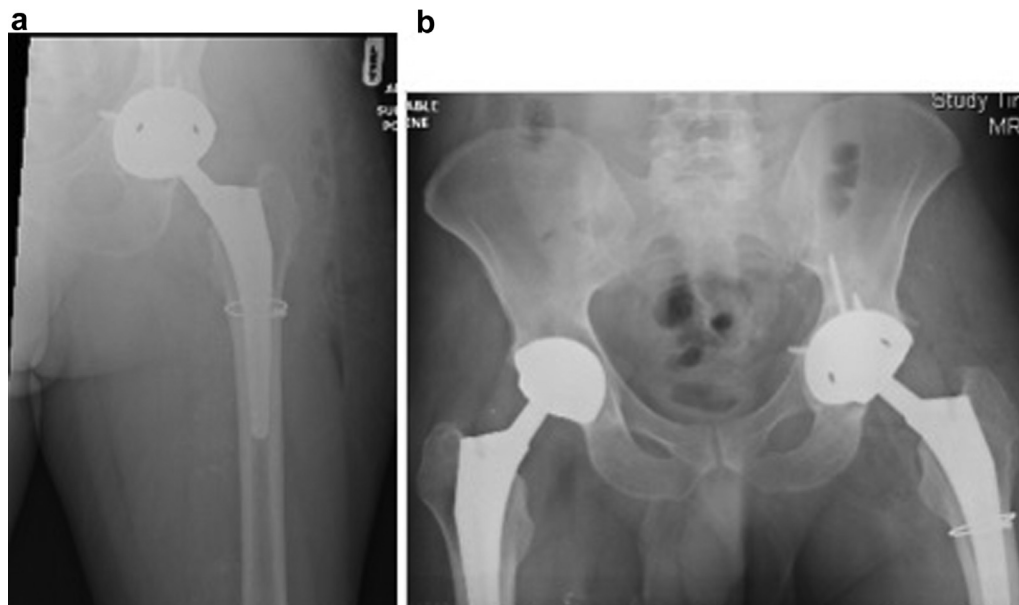

Figure 2. AP left hip (a) and pelvis radiographs (b) after left revision total hip arthroplasty to ceramic head with polyethylene liner.

Download English Version:

<https://daneshyari.com/en/article/8796049>

Download Persian Version:

<https://daneshyari.com/article/8796049>

[Daneshyari.com](https://daneshyari.com)