Author's Accepted Manuscript

Endoscopic management of anterior and posterior epistaxis

Kent Lam, Amber Luong, William C. Yao



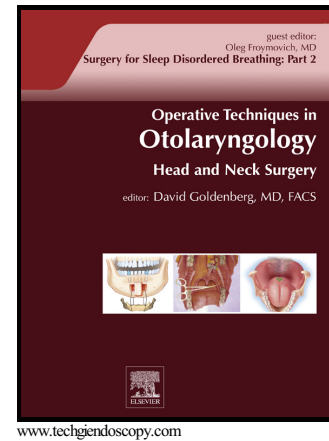

PII: S1043-1810(17)30086-6
DOI: <http://dx.doi.org/10.1016/j.otot.2017.08.002>
Reference: YOTOT784

To appear in: *Operative Techniques in Otolaryngology - Head and Neck Surgery*

Cite this article as: Kent Lam, Amber Luong and William C. Yao, Endoscopic management of anterior and posterior epistaxis, *Operative Techniques in Otolaryngology - Head and Neck Surgery*, <http://dx.doi.org/10.1016/j.otot.2017.08.002>

This is a PDF file of an unedited manuscript that has been accepted for publication. As a service to our customers we are providing this early version of the manuscript. The manuscript will undergo copyediting, typesetting, and review of the resulting galley proof before it is published in its final citable form. Please note that during the production process errors may be discovered which could affect the content, and all legal disclaimers that apply to the journal pertain.

Endoscopic Management of Anterior and Posterior Epistaxis

Kent Lam, MD¹; Amber Luong, MD, PhD², William C. Yao, MD²

Author affiliations: ¹Department of Otolaryngology—Head and Neck Surgery, Eastern Virginia Medical School, Norfolk, VA; ²Department of Otorhinolaryngology—Head and Neck Surgery, McGovern Medical School at the University of Texas Health Science Center, Houston, TX

Correspondence to: Kent Lam, MD, Department of Otolaryngology—Head and Neck Surgery, Eastern Virginia Medical School, 600 Gresham Drive, Suite 1100, Norfolk, VA 23507, 757.388.2721, fax 757.388.6201, lamkk@evms.edu.

Conflict of Interest: AL received consulting fees from 480 Biomedical, Aerin Medical, ENTvantage, and Medtronic. The Department of Otolaryngology at the McGovern Medical School received research funds from Intersect ENT and Allakos.

Download English Version:

<https://daneshyari.com/en/article/8806898>

Download Persian Version:

<https://daneshyari.com/article/8806898>

[Daneshyari.com](https://daneshyari.com)