

Accepted Manuscript

Sinonasal NUT carcinoma: clinicopathological and cytogenetic analysis with autopsy findings

Hiroshi Minato MD, PhD, Eriko Kobayashi MD, PhD, Satoko Nakada MD, Nozomu Kurose MD, PhD, Mio Tanaka MD, PhD, Yukichi Tanaka MD, PhD, Shioto Suzuki MD, PhD, Fumihiko Tanioka MD, PhD, Yutaka Saikawa MD, PhD, Takaki Miwa MD, PhD, Takayuki Nojima MD, PhD



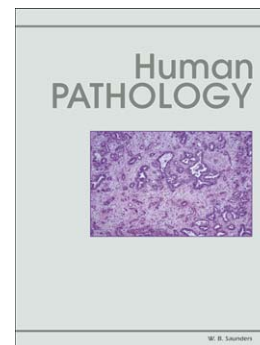

PII: S0046-8177(17)30380-5
DOI: doi: [10.1016/j.humpath.2017.10.011](https://doi.org/10.1016/j.humpath.2017.10.011)
Reference: YHUPA 4367

To appear in: *Human Pathology*

Received date: 3 August 2017
Revised date: 28 September 2017
Accepted date: 11 October 2017

Please cite this article as: Minato Hiroshi, Kobayashi Eriko, Nakada Satoko, Kurose Nozomu, Tanaka Mio, Tanaka Yukichi, Suzuki Shioto, Tanioka Fumihiko, Saikawa Yutaka, Miwa Takaki, Nojima Takayuki, Sinonasal NUT carcinoma: clinicopathological and cytogenetic analysis with autopsy findings, *Human Pathology* (2017), doi: [10.1016/j.humpath.2017.10.011](https://doi.org/10.1016/j.humpath.2017.10.011)

This is a PDF file of an unedited manuscript that has been accepted for publication. As a service to our customers we are providing this early version of the manuscript. The manuscript will undergo copyediting, typesetting, and review of the resulting proof before it is published in its final form. Please note that during the production process errors may be discovered which could affect the content, and all legal disclaimers that apply to the journal pertain.

Sinonasal NUT carcinoma: clinicopathological and cytogenetic analysis with autopsy findings

Hiroshi Minato, MD, PhD^{a,b,*}, Eriko Kobayashi, MD, PhD^{a,c}, Satoko Nakada, MD^a, Nozomu Kurose, MD, PhD^a, Mio Tanaka, MD, PhD^d, Yukichi Tanaka, MD, PhD^d, Shioto Suzuki, MD, PhD^e, Fumihiko Tanioka, MD, PhD^e, Yutaka Saikawa, MD, PhD^f, Takaki Miwa, MD, PhD^g, Takayuki Nojima, MD, PhD^{a,h}

^aDepartment of Pathology and Laboratory Medicine, Kanazawa Medical University, Ishikawa, 9200293, Japan.

^bDepartment of Diagnostic Pathology, Ishikawa Prefectural Central Hospital, Ishikawa, 9208201, Japan.

^cDivision of Tumor Pathology, Department of Pathological Sciences, Faculty of Medical Sciences, University of Fukui, Fukui, 9101104, Japan.

^dDepartment of Pathology, Kanagawa Children's Medical Center, Yokohama, 2320066, Japan.

^eDivision of Pathology, Iwata City Hospital, Shizuoka, Japan.

^fDepartment of Pediatrics, Kanazawa Medical University, Ishikawa, 9200293, Japan.

^gDepartment of Otorhinolaryngology, Kanazawa Medical University, Ishikawa, 9200293, Japan

^hDepartment of Orthopedics, School of Medicine, Kanazawa University, Ishikawa, 9200934, Japan

Download English Version:

<https://daneshyari.com/en/article/8807683>

Download Persian Version:

<https://daneshyari.com/article/8807683>

[Daneshyari.com](https://daneshyari.com)