

Accepted Manuscript

A novel sclerosing atypical lipomatous tumor/well-differentiated liposarcoma in a 7-year-old girl: Report of a case with molecular confirmation

Ran Peng MD, Huijiao Chen MD, Xuanta Yang MD, Xianliang Zhang MD, Zhang Zhang MD, PhD, Xin He MD, Hongying Zhang MD, PhD

PII: S0046-8177(17)30237-X
DOI: doi: [10.1016/j.humpath.2017.06.015](https://doi.org/10.1016/j.humpath.2017.06.015)
Reference: YHUPA 4269

To appear in: *Human Pathology*

Received date: 5 May 2017
Revised date: 5 June 2017
Accepted date: 21 June 2017



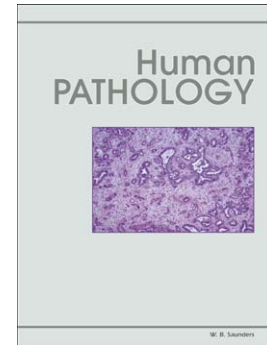

Please cite this article as: Peng Ran, Chen Huijiao, Yang Xuanta, Zhang Xianliang, Zhang Zhang, He Xin, Zhang Hongying, A novel sclerosing atypical lipomatous tumor/well-differentiated liposarcoma in a 7-year-old girl: Report of a case with molecular confirmation, *Human Pathology* (2017), doi: [10.1016/j.humpath.2017.06.015](https://doi.org/10.1016/j.humpath.2017.06.015)

This is a PDF file of an unedited manuscript that has been accepted for publication. As a service to our customers we are providing this early version of the manuscript. The manuscript will undergo copyediting, typesetting, and review of the resulting proof before it is published in its final form. Please note that during the production process errors may be discovered which could affect the content, and all legal disclaimers that apply to the journal pertain.

A novel sclerosing atypical lipomatous tumor/well-differentiated liposarcoma in a 7-year-old girl: Report of a case with molecular confirmation^{☆,☆☆}

Ran Peng MD^a, Huijiao Chen MD^a, Xuanta Yang MD^b, Xianliang Zhang MD^a, Zhang Zhang MD, PhD^a, Xin He MD^a, Hongying Zhang, MD, PhD,^{a,*}

^a Department of Pathology, West China Hospital, Sichuan University, Chengdu, Sichuan, China;

^b Department of Pathology, The first people's Hospital of Yunnan Province (Affiliated Hospital of Kunming University of Science and Technology), Kunming, Yunnan, China

[☆] Competing interest: The authors have no conflicts of interest to declare.

^{☆☆} Funding/Support: This work was supported by the National Natural Science Foundation of China (No. 81472510, 81272944).

*Corresponding author at: Department of Pathology, West China Hospital, Sichuan University, Guoxuexiang 37, 610041, Chengdu, Sichuan, China; Tel.: +86 28 85423847; Fax: +86 28 85422698; E-mail: hy_zhang@scu.edu.cn.

Download English Version:

<https://daneshyari.com/en/article/8807684>

Download Persian Version:

<https://daneshyari.com/article/8807684>

[Daneshyari.com](https://daneshyari.com)