

Accepted Manuscript

Cardiac pathologic findings in three unusual cases of sudden cardiac death related to anorexiants drugs

Ornella Leone, Valentina Agostini, Alberto Foà, Bruna Cerbelli, Ciria Rosaria Tiziana di Gioia, Mariarosaria Aromatario, Costantino Ciallella, Joaquin Lucena, Giulia d'Amati

PII: S0046-8177(17)30359-3
DOI: doi: [10.1016/j.humpath.2017.09.014](https://doi.org/10.1016/j.humpath.2017.09.014)
Reference: YHUPA 4356

To appear in: *Human Pathology*

Received date: 2 August 2017
Revised date: 11 September 2017
Accepted date: 22 September 2017



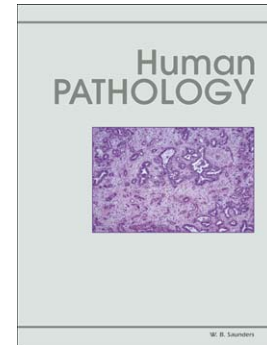

Please cite this article as: Leone Ornella, Agostini Valentina, Foà Alberto, Cerbelli Bruna, di Gioia Ciria Rosaria Tiziana, Aromatario Mariarosaria, Ciallella Costantino, Lucena Joaquin, d'Amati Giulia, Cardiac pathologic findings in three unusual cases of sudden cardiac death related to anorexiants drugs, *Human Pathology* (2017), doi: [10.1016/j.humpath.2017.09.014](https://doi.org/10.1016/j.humpath.2017.09.014)

This is a PDF file of an unedited manuscript that has been accepted for publication. As a service to our customers we are providing this early version of the manuscript. The manuscript will undergo copyediting, typesetting, and review of the resulting proof before it is published in its final form. Please note that during the production process errors may be discovered which could affect the content, and all legal disclaimers that apply to the journal pertain.

Cardiac pathologic findings in three unusual cases of sudden cardiac death related to anorexiants drugs

Ornella Leone^{a*}, Valentina Agostini^a, Alberto Foà^b, Bruna Cerbelli^c, Cira Rosaria Tiziana di Gioia^c, Mariarosaria Aromatario^d, Costantino Ciallella^d, Joaquin Lucena^e, and Giulia d'Amati^{c*}

^a Department of Pathology, S. Orsola-Malpighi University Hospital, Bologna, 40138, Italy.

^b Cardiology, Department of Experimental, Diagnostic and Specialty Medicine, S. Orsola-Malpighi University Hospital, Bologna, 40138, Italy.

^c Department of Radiological, Oncological and Pathological Sciences, Sapienza, University of Rome, Rome, 00161, Italy.

^d Department of Anatomical, Histological, Forensic and Orthopaedic Sciences, Sapienza, University of Rome, Rome, 00161, Italy.

^e Department of Forensic Pathology, Institute of Legal Medicine and Forensic Sciences, Seville, 41015, Spain.

All the authors take responsibility for all aspects of the reliability and freedom from bias of the data presented and their discussed interpretation.

*Corresponding Authors:

Ornella Leone: Department of Pathology, pad. 18, S. Orsola-Malpighi University Hospital, Via Massarenti 9, 40138 Bologna, Italy. Tel: +39 0512144511; Fax: +39 0516364571; Email: ornella.leone@aosp.bo.it

Giulia d'Amati: Department of Radiological, Oncological and Pathological Sciences, Sapienza University of Rome, Policlinico Umberto I, Viale Regina Elena 324, 00161 Rome, Italy. Tel: +39 0649973332; Fax: +39 064461484; Email: giulia.damati@uniroma1.it

Download English Version:

<https://daneshyari.com/en/article/8807752>

Download Persian Version:

<https://daneshyari.com/article/8807752>

[Daneshyari.com](https://daneshyari.com)