

Accepted Manuscript

EBV-positive mucocutaneous ulcer arising in a post-hematopoietic cell transplant patient followed by polymorphic post-transplant lymphoproliferative disorder and cytomegalovirus colitis

Akira Satou MD, PhD, Akio Kohno MD, PhD, Ryuichi Fukuyama MD, PhD, Ahmed Ali Elsayed MD, PhD, Shigeo Nakamura MD, PhD

PII: S0046-8177(16)30192-7
DOI: doi: [10.1016/j.humpath.2016.08.001](https://doi.org/10.1016/j.humpath.2016.08.001)
Reference: YHUPA 3979

To appear in: *Human Pathology*

Received date: 6 May 2016
Revised date: 1 August 2016
Accepted date: 11 August 2016



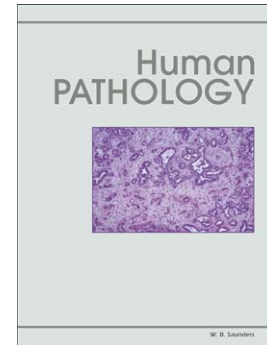

Please cite this article as: Satou Akira, Kohno Akio, Fukuyama Ryuichi, Elsayed Ahmed Ali, Nakamura Shigeo, EBV-positive mucocutaneous ulcer arising in a post-hematopoietic cell transplant patient followed by polymorphic post-transplant lymphoproliferative disorder and cytomegalovirus colitis, *Human Pathology* (2016), doi: [10.1016/j.humpath.2016.08.001](https://doi.org/10.1016/j.humpath.2016.08.001)

This is a PDF file of an unedited manuscript that has been accepted for publication. As a service to our customers we are providing this early version of the manuscript. The manuscript will undergo copyediting, typesetting, and review of the resulting proof before it is published in its final form. Please note that during the production process errors may be discovered which could affect the content, and all legal disclaimers that apply to the journal pertain.

Case study

EBV-positive mucocutaneous ulcer arising in a post-hematopoietic cell transplant patient followed by polymorphic post-transplant lymphoproliferative disorder and cytomegalovirus colitis

Akira Satou, MD, PhD ^{1, 2, 4}, Akio Kohno, MD, PhD ³, Ryuichi Fukuyama, MD, PhD ⁴, Ahmed Ali Elsayed, MD, PhD ^{1, 5}, and Shigeo Nakamura, MD, PhD ¹

¹Department of Pathology and Laboratory Medicine, Nagoya University Hospital, Nagoya, Department of Surgical Pathology, Aichi Medical University Hospital, Nagakute, Department of ³Hematology and Oncology and ⁴Diagnostic Pathology, Konan Kosei Hospital, Konan, Japan, and ⁵Department of Pathology, Faculty of Medicine, Mansoura University, Mansoura, Egypt

Correspondence and reprint requests to Dr. Akira Satou,

Department of Pathology and Laboratory medicine, Nagoya University Hospital
65 Tsurumai-cho, Showa-ku, Nagoya 466-8550, Japan

Tel: +81-52-744-2896

Fax: +81-52-744-2897

E-mail: sato.akira@med.nagoya-u.ac.jp

Running head: EBVMCU arising in post-HCT patient followed by malignant lymphoma

Key words: EBV⁺ mucocutaneous ulcer, hematopoietic cell transplant, EBV⁺ post-transplant lymphoproliferative disorder, immunodeficiency

Conflict of Interest and Source of Funding: The authors declare no competing financial interests.

Download English Version:

<https://daneshyari.com/en/article/8807811>

Download Persian Version:

<https://daneshyari.com/article/8807811>

[Daneshyari.com](https://daneshyari.com)