

## Accepted Manuscript

Sarcomatoid Adrenocortical Carcinoma: A Comprehensive Pathological, Immunohistochemical and Targeted Next-Generation Sequencing Analysis

Thomas G. Papathomas MD, PhD, Eleonora Duregon MD, Esther Korpershoek PhD, David F. Restuccia PhD, Ronald van Marion, Rocco Cappellesso MD, Nathalie Sturm MD, PhD, Giulio Rossi MD, PhD, Antonella Coli MD, Nicola Zucchini MD, Hans Stoop PhD, Wolter Oosterhuis MD, PhD, Laura Ventura PhD, Marco Volante MD, PhD, Ambrogio Fassina MD, PhD, Winand N.M. Dinjens PhD, Mauro Papotti MD, PhD, Ronald R. de Krijger MD, PhD

PII: S0046-8177(16)30204-0  
DOI: doi: [10.1016/j.humpath.2016.08.006](https://doi.org/10.1016/j.humpath.2016.08.006)  
Reference: YHUPA 3991

To appear in: *Human Pathology*

Received date: 7 April 2016  
Revised date: 3 August 2016  
Accepted date: 18 August 2016

Please cite this article as: Papathomas Thomas G., Duregon Eleonora, Korpershoek Esther, Restuccia David F., van Marion Ronald, Cappellesso Rocco, Sturm Nathalie, Rossi Giulio, Coli Antonella, Zucchini Nicola, Stoop Hans, Oosterhuis Wolter, Ventura Laura, Volante Marco, Fassina Ambrogio, Dinjens Winand N.M., Papotti Mauro, de Krijger Ronald R., Sarcomatoid Adrenocortical Carcinoma: A Comprehensive Pathological, Immunohistochemical and Targeted Next-Generation Sequencing Analysis, *Human Pathology* (2016), doi: [10.1016/j.humpath.2016.08.006](https://doi.org/10.1016/j.humpath.2016.08.006)

This is a PDF file of an unedited manuscript that has been accepted for publication. As a service to our customers we are providing this early version of the manuscript. The manuscript will undergo copyediting, typesetting, and review of the resulting proof before it is published in its final form. Please note that during the production process errors may be discovered which could affect the content, and all legal disclaimers that apply to the journal pertain.



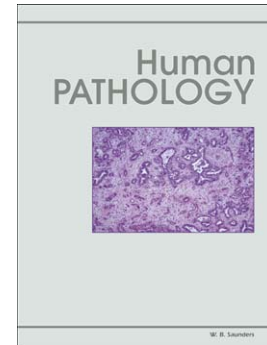

## Title Page

**Sarcomatoid Adrenocortical Carcinoma: A Comprehensive Pathological, Immunohistochemical and Targeted Next-Generation Sequencing Analysis.**

**Thomas G. Papathomas MD, PhD <sup>1,2 \*</sup>, Eleonora Duregon MD <sup>3 \*</sup>, Esther Korpershoek PhD <sup>4</sup>, David F. Restuccia PhD <sup>5</sup>, Ronald van Marion <sup>6</sup>, Rocco Cappellesso MD <sup>7</sup>, Nathalie Sturm MD, PhD <sup>8</sup>, Giulio Rossi MD, PhD <sup>9</sup>, Antonella Coli MD <sup>10</sup>, Nicola Zucchini MD <sup>11</sup>, Hans Stoop PhD <sup>12</sup>, Wolter Oosterhuis MD, PhD <sup>13</sup>, Laura Ventura PhD <sup>14</sup>, Marco Volante MD, PhD <sup>15</sup>, Ambrogio Fassina MD, PhD <sup>16</sup>, Winand N.M. Dinjens PhD <sup>17</sup>, Mauro Papotti MD, PhD <sup>18 \*</sup>, Ronald R. de Krijger MD, PhD <sup>19, 20</sup>**

\*

\* equal contribution

**1. Department of Pathology, Erasmus MC Cancer Institute, University Medical Center Rotterdam, Rotterdam 3015 GE, The Netherlands. Electronic address: [t.papathomas@erasmusmc.nl](mailto:t.papathomas@erasmusmc.nl)**

**2. Department of Histopathology, King's College Hospital, Denmark Hill, London SE5 9RS, UK. Electronic address: [thomaspapathomas@nhs.net](mailto:thomaspapathomas@nhs.net)**

**3. Department of Oncology, University of Turin, Orbassano 10043, Turin, Italy. Electronic address: [eleonora.duregon@unito.it](mailto:eleonora.duregon@unito.it)**

**4. Department of Pathology, Erasmus MC Cancer Institute, University Medical Center Rotterdam, Rotterdam 3015 GE, The Netherlands. Electronic address: [e.korpershoek.1@erasmusmc.nl](mailto:e.korpershoek.1@erasmusmc.nl)**

**5. Department of Pathology, Erasmus MC Cancer Institute, University Medical Center Rotterdam, Rotterdam 3015 GE, The Netherlands. Electronic address: [restuccia.david@gmail.com](mailto:restuccia.david@gmail.com)**

**6. Department of Pathology, Erasmus MC Cancer Institute, University Medical Center Rotterdam, Rotterdam 3015 GE, The Netherlands. Electronic address: [r.vanmarion@erasmusmc.nl](mailto:r.vanmarion@erasmusmc.nl)**

**7. Department of Diagnostic Medical Sciences and Special Therapies, Surgical Pathology and Cytopathology Unit, University of Padova, Padova 35121, Italy. Electronic address: [rocco.cappellesso@gmail.com](mailto:rocco.cappellesso@gmail.com)**

**8. Department of Pathology, CHU Albert Michallon, Grenoble 38043, France. Electronic address: [NSturm@chu-grenoble.fr](mailto:NSturm@chu-grenoble.fr)**

Download English Version:

<https://daneshyari.com/en/article/8807822>

Download Persian Version:

<https://daneshyari.com/article/8807822>

[Daneshyari.com](https://daneshyari.com)