

Accepted Manuscript

Primary Angiomatoid Fibrous Histiocytoma of the Lung with Mediastinal Lymph Node Metastasis

Chee Kiang Tay MBBS,MRCP (Lond), Mariko Siyue Koh MBBS,MRCP(UK), Angela Takano MD, Marie Christine Aubry MD, William R. Sukov MD, Andrew L. Folpe MD

PII: S0046-8177(16)30176-9
DOI: doi: [10.1016/j.humpath.2016.07.022](https://doi.org/10.1016/j.humpath.2016.07.022)
Reference: YHUPA 3970

To appear in: *Human Pathology*

Received date: 9 March 2016
Revised date: 20 June 2016
Accepted date: 22 July 2016



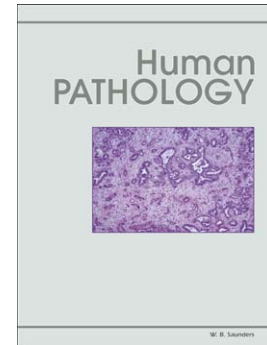

Please cite this article as: Tay Chee Kiang, Koh Mariko Siyue, Takano Angela, Aubry Marie Christine, Sukov William R., Folpe Andrew L., Primary Angiomatoid Fibrous Histiocytoma of the Lung with Mediastinal Lymph Node Metastasis, *Human Pathology* (2016), doi: [10.1016/j.humpath.2016.07.022](https://doi.org/10.1016/j.humpath.2016.07.022)

This is a PDF file of an unedited manuscript that has been accepted for publication. As a service to our customers we are providing this early version of the manuscript. The manuscript will undergo copyediting, typesetting, and review of the resulting proof before it is published in its final form. Please note that during the production process errors may be discovered which could affect the content, and all legal disclaimers that apply to the journal pertain.

**Primary Angiomatoid Fibrous Histiocytoma of the Lung with Mediastinal
Lymph Node Metastasis**

Chee Kiang Tay. MBBS, MRCP (Lond)^a

Mariko Siyue Koh. MBBS, MRCP (UK)^a

Angela Takano. MD^b

Marie Christine Aubry. MD^c

William R Sukov. MD^d

Andrew L Folpe. MD^c

^a Department of Respiratory and Critical Care Medicine, Singapore General Hospital

^b Department of Pathology, Singapore General Hospital/Duke-NUS Graduate
Medical School

^c Department of Laboratory Medicine and Pathology, Division of Anatomic Pathology,
Mayo Clinic, Rochester, MN, USA

^d Division of Laboratory Genetics, Mayo Clinic, Rochester, MN, USA

Correspondence: Andrew L. Folpe, M.D., Department of Laboratory Medicine and
Pathology, Mayo Clinic, 200 First Street SW, Rochester, MN, USA 55905; email:
folpe.andrew@mayo.edu; phone: 507-266-9229; fax: 507-284-1875

Download English Version:

<https://daneshyari.com/en/article/8807829>

Download Persian Version:

<https://daneshyari.com/article/8807829>

[Daneshyari.com](https://daneshyari.com)