

## Accepted Manuscript

Congenital medulloblastoma: Fetal and postnatal longitudinal observation with quantitative MRI

Alexandra M. Korostyshevskaya, Andrey A. Savelov, Liudmila I. Papusha, Alexander E. Druy, Vasily L. Yarnykh



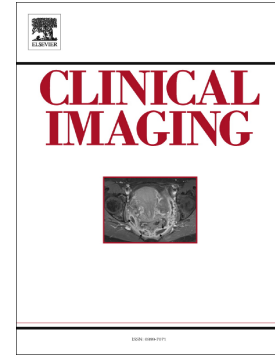

PII: S0899-7071(18)30170-0  
DOI: doi:[10.1016/j.clinimag.2018.06.001](https://doi.org/10.1016/j.clinimag.2018.06.001)  
Reference: JCT 8476  
To appear in: *Clinical Imaging*  
Received date: 21 February 2018  
Revised date: 21 May 2018  
Accepted date: 4 June 2018

Please cite this article as: Alexandra M. Korostyshevskaya, Andrey A. Savelov, Liudmila I. Papusha, Alexander E. Druy, Vasily L. Yarnykh , Congenital medulloblastoma: Fetal and postnatal longitudinal observation with quantitative MRI. Jct (2017), doi:[10.1016/j.clinimag.2018.06.001](https://doi.org/10.1016/j.clinimag.2018.06.001)

This is a PDF file of an unedited manuscript that has been accepted for publication. As a service to our customers we are providing this early version of the manuscript. The manuscript will undergo copyediting, typesetting, and review of the resulting proof before it is published in its final form. Please note that during the production process errors may be discovered which could affect the content, and all legal disclaimers that apply to the journal pertain.

**Congenital medulloblastoma: fetal and postnatal longitudinal observation with quantitative MRI**

Alexandra M. Korostyshevskaya, MD, PhD,<sup>a,\*</sup> Andrey A. Savelov, PhD,<sup>a</sup> Liudmila I. Papusha, MD, PhD,<sup>b</sup> Alexander E. Druy MD, PhD,<sup>b</sup> and Vasily L. Yarnykh, PhD<sup>c,d</sup>

<sup>a</sup>Institute “International Tomography Center” of the Siberian Branch of the Russian Academy of Sciences, Novosibirsk, Russian Federation.

<sup>b</sup>Dmitry Rogachev National Research Center of Pediatric Hematology, Oncology and Immunology, Moscow, Russian Federation

<sup>c</sup>Department of Radiology, University of Washington, Seattle, WA, USA.

<sup>d</sup>Research Institute of Biology and Biophysics, National Research Tomsk State University, Tomsk, Russian Federation.

**\*Corresponding Author:**

Alexandra M. Korostyshevskaya, MD, PhD

Institute “International Tomography Center” of the Siberian Branch of the Russian Academy of Sciences, Novosibirsk, Russian Federation,

Institutskaya 3A, Novosibirsk, Russia, 630090

Phone: +79039033436, Email: koro@tomo.nsc.ru

Download English Version:

<https://daneshyari.com/en/article/8821299>

Download Persian Version:

<https://daneshyari.com/article/8821299>

[Daneshyari.com](https://daneshyari.com)