

Accepted Manuscript

The use of computed tomography in the diagnosis of abdominal cocoon

Ujjwal Gors, Pankaj Gupta, Harshal S. Mandavdhare, Harjeet Singh, Usha Dutta, Vishal Sharma



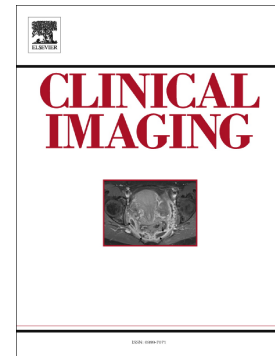

PII: S0899-7071(18)30063-9
DOI: doi:[10.1016/j.clinimag.2018.03.014](https://doi.org/10.1016/j.clinimag.2018.03.014)
Reference: JCT 8418

To appear in:

Received date: 26 January 2018
Revised date: 13 March 2018
Accepted date: 19 March 2018

Please cite this article as: Ujjwal Gors, Pankaj Gupta, Harshal S. Mandavdhare, Harjeet Singh, Usha Dutta, Vishal Sharma , The use of computed tomography in the diagnosis of abdominal cocoon. The address for the corresponding author was captured as affiliation for all authors. Please check if appropriate. Jct(2017), doi:[10.1016/j.clinimag.2018.03.014](https://doi.org/10.1016/j.clinimag.2018.03.014)

This is a PDF file of an unedited manuscript that has been accepted for publication. As a service to our customers we are providing this early version of the manuscript. The manuscript will undergo copyediting, typesetting, and review of the resulting proof before it is published in its final form. Please note that during the production process errors may be discovered which could affect the content, and all legal disclaimers that apply to the journal pertain.

The use of computed tomography in the diagnosis of abdominal cocoon**Brief title: Computed tomography for abdominal cocoon****Authors**

Ujjwal Gorsl*

Pankaj Gupta*

Harshal S Mandavdhare

Harjeet Singh

Usha Dutta

Vishal Sharma

Affiliations

Department of Gastroenterology, Radiodiagnosis and Imaging and Surgery, Postgraduate
Institute of Medical Education and Research, Chandigarh, India

Corresponding Author:

Vishal Sharma, Department of Gastroenterology, Postgraduate Institute of Medical Education
and Research, Chandigarh, India

docvishalsharma@gmail.com

+917087008099

*Contributed equally

UG: Conceived, Reporting the radiological findings

PG: Reporting the radiological findings, Manuscript drafting and revision

HSM: Clinical care, Manuscript drafting, revision and approval

Download English Version:

<https://daneshyari.com/en/article/8821398>

Download Persian Version:

<https://daneshyari.com/article/8821398>

[Daneshyari.com](https://daneshyari.com)