

Accepted Manuscript

Endorectal MR imaging of prostate cancer: Evaluation of tumor capsular contact length as a sign of extracapsular extension

Gustavo Mendez, Bryan R. Foster, Xin Li, Jackilen Shannon, Mark Garzotto, Christopher L. Amling, Fergus V. Coakley



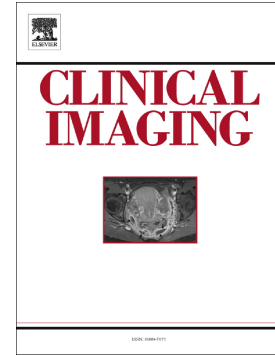

PII: S0899-7071(18)30100-1
DOI: doi:[10.1016/j.clinimag.2018.04.020](https://doi.org/10.1016/j.clinimag.2018.04.020)
Reference: JCT 8446

To appear in:

Received date: 6 November 2017
Revised date: 11 April 2018
Accepted date: 24 April 2018

Please cite this article as: Gustavo Mendez, Bryan R. Foster, Xin Li, Jackilen Shannon, Mark Garzotto, Christopher L. Amling, Fergus V. Coakley , Endorectal MR imaging of prostate cancer: Evaluation of tumor capsular contact length as a sign of extracapsular extension. The address for the corresponding author was captured as affiliation for all authors. Please check if appropriate. Jct(2017), doi:[10.1016/j.clinimag.2018.04.020](https://doi.org/10.1016/j.clinimag.2018.04.020)

This is a PDF file of an unedited manuscript that has been accepted for publication. As a service to our customers we are providing this early version of the manuscript. The manuscript will undergo copyediting, typesetting, and review of the resulting proof before it is published in its final form. Please note that during the production process errors may be discovered which could affect the content, and all legal disclaimers that apply to the journal pertain.

Endorectal MR imaging of prostate cancer: Evaluation of tumor capsular contact length as a sign of extracapsular extension

Gustavo Mendez MD, Bryan R. Foster MD,
Xin Li PhD, Jackilen Shannon PhD, Mark Garzotto MD,
Christopher L. Amling MD, Fergus V. Coakley MD.

Department of Diagnostic Radiology (GM, BRF, FVC),
Advanced Imaging Research Center (XL),
OHSU-PSU School of Public Health (JS),
And Department of Urology (MG, CLA),
Portland VA Medical Center (MG),
Oregon Health & Science University,
3181 SW Sam Jackson Park Road, Mail Code: L340,
Portland, OR 97239

Gustavo Mendez: Gustavo.Mendez@uchospitals.edu; Bryan R. Foster:
fosterbr@ohsu.edu; Xin Li: lxin@ohsu.edu; Jackilen Shannon:
shannoja@ohsu.edu;
Mark Garzotto: garzotto@ohsu.edu; Christopher L. Amling: amling@ohsu.edu;
Fergus
V. Coakley: coakleyf@ohsu.edu

Address for correspondence

Dr. Gustavo Mendez, Resident Physician, Department of Radiology,
University of Chicago,
5841 S. Maryland Ave.
M/C 2026
Chicago, IL 60637
Tel: 773.834.9980
Fax: 773.834.6237
Email: Gustavo.Mendez@uchospitals.edu

*XL and JS supported by DOD Synergy Award W81XWH-12-1-0169
PC110361P1*

This study was a retrospective analysis approved by our institutional review board.

Download English Version:

<https://daneshyari.com/en/article/8821406>

Download Persian Version:

<https://daneshyari.com/article/8821406>

[Daneshyari.com](https://daneshyari.com)