Accepted Manuscript

Imaging in gastric anisakiasis

Usha R. Lalchandani, William J. Weadock, Graham F. Brady, Ashish P. Wasnik

PII: S0899-7071(18)30098-6

DOI: doi:10.1016/j.clinimag.2018.04.018

Reference: JCT 8444

To appear in:

Received date: 21 February 2018
Revised date: 12 April 2018
Accepted date: 24 April 2018

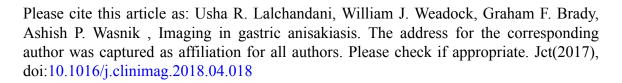

This is a PDF file of an unedited manuscript that has been accepted for publication. As a service to our customers we are providing this early version of the manuscript. The manuscript will undergo copyediting, typesetting, and review of the resulting proof before it is published in its final form. Please note that during the production process errors may be discovered which could affect the content, and all legal disclaimers that apply to the journal pertain.



ACCEPTED MANUSCRIPT

Imaging in Gastric Anisakiasis

(Short Title: Imaging in Gastric Anisakiasis)

Case Report manuscript

Usha R. Lalchandani ¹, William J. Weadock², Graham F. Brady ¹, Ashish P. Wasnik ²

Author Affiliations:

- 1. Department of Internal Medicine
 - 2. Department of Radiology

University of Michigan Health System,

1500 E. Medical Center Dr., Ann Arbor, Michigan- 48109

Corresponding Author:

Ashish P. Wasnik, MD
Department of Radiology
University of Michigan Health System
1500 E. Medical Center Drive
Ann Arbor, Michigan 48109
E-mail: ashishw@med.umich.edu

Tel: 734-232-9048 Fax: 734- 615-1276

Disclosure: All the authors have no financial relationship or conflict of interest relevant to this manuscript

• This work has not been presented or published elsewhere and is not under consideration for publication elsewhere.

Abstract:

Download English Version:

https://daneshyari.com/en/article/8821407

Download Persian Version:

https://daneshyari.com/article/8821407

<u>Daneshyari.com</u>