Accepted Manuscript

Aorto-left atrial fistula diagnosed with computed tomographic angiography: A case report

Nicholas Voutsinas, Aalap Chokshi, Michael Chung, Matthew Cham, Gina LaRocca, Javier Sanz, Adam Jacobi

PII: S0899-7071(18)30080-9

DOI: doi:10.1016/j.clinimag.2018.04.009

Reference: JCT 8435

To appear in:

Received date: 2 February 2018 Revised date: 23 March 2018 Accepted date: 11 April 2018

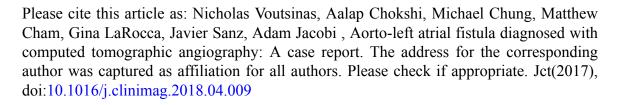

This is a PDF file of an unedited manuscript that has been accepted for publication. As a service to our customers we are providing this early version of the manuscript. The manuscript will undergo copyediting, typesetting, and review of the resulting proof before it is published in its final form. Please note that during the production process errors may be discovered which could affect the content, and all legal disclaimers that apply to the journal pertain.



ACCEPTED MANUSCRIPT

Title: Aorto-Left Atrial Fistula diagnosed with Computed Tomographic Angiography: A Case Report

Authors: Nicholas Voutsinas MD, Aalap Chokshi MD, Michael Chung MD, Matthew Cham MD, Gina LaRocca MD, Javier Sanz MD, Adam Jacobi MD

Authors Email Addresses, Institution Affiliations:

Nicholas Voutsinas MD: nicholas.voutsinas@mountsinai.org; Department of Radiology, Icahn School of Medicine at Mount Sinai Hospital.

Aalap Chokshi MD: aalap.chokshi@mountsinai.org; Department of Cardiology, Icahn School of Medicine at Mount Sinai Hospital.

Michael Chung MD: michael.chung@mountsinai.org; Department of Radiology, Icahn School of Medicine at Mount Sinai Hospital.

Matthew Cham MD: matthew.cham@mountsinai.org; Department of Radiology, Icahn School of Medicine at Mount Sinai Hospital.

Gina LaRocca MD: gina.larocca@mountsinai.org; Department of Cardiology, Icahn School of Medicine at Mount Sinai Hospital.

Javier Sanz MD: javier.sanz@mountsinai.org; Department of Cardiology, Icahn School of Medicine at Mount Sinai Hospital.

Adam Jacobi MD: adam.jacobi@mountsinai.org; Department of Radiology, Icahn School of Medicine at Mount Sinai Hospital.

Mailing Address:

Nicholas Voutsinas, MD Mount Sinai Hospital One Gustave Levy Place, Box 1234 New York, New York, 10029, USA

Download English Version:

https://daneshyari.com/en/article/8821430

Download Persian Version:

https://daneshyari.com/article/8821430

<u>Daneshyari.com</u>