

## Accepted Manuscript

Lobular capillary hemangioma of the mandible: A case report

Cynthia Chan, Michael Iv, Nancy Fischbein, Hisham Dahmouh



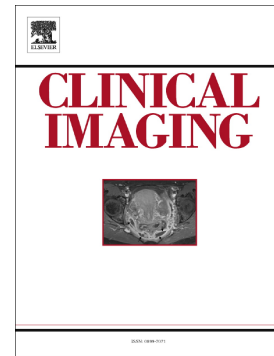

PII: S0899-7071(18)30083-4  
DOI: doi:[10.1016/j.clinimag.2018.04.012](https://doi.org/10.1016/j.clinimag.2018.04.012)  
Reference: JCT 8438

To appear in:

Received date: 16 December 2017  
Revised date: 3 April 2018  
Accepted date: 12 April 2018

Please cite this article as: Cynthia Chan, Michael Iv, Nancy Fischbein, Hisham Dahmouh , Lobular capillary hemangioma of the mandible: A case report. The address for the corresponding author was captured as affiliation for all authors. Please check if appropriate. Jct(2017), doi:[10.1016/j.clinimag.2018.04.012](https://doi.org/10.1016/j.clinimag.2018.04.012)

This is a PDF file of an unedited manuscript that has been accepted for publication. As a service to our customers we are providing this early version of the manuscript. The manuscript will undergo copyediting, typesetting, and review of the resulting proof before it is published in its final form. Please note that during the production process errors may be discovered which could affect the content, and all legal disclaimers that apply to the journal pertain.

Lobular Capillary Hemangioma of the Mandible: A Case Report

Cynthia Chan, MD<sup>1</sup>

Corresponding author

Email: [chancynt@stanford.edu](mailto:chancynt@stanford.edu)

Ph: 650-725-6344

Michael Iv, MD<sup>1</sup>

Nancy Fischbein, MD<sup>1</sup>

Hisham Dahmouh, MD<sup>1</sup>

<sup>1</sup>Stanford University School of Medicine

300 Pasteur Drive, Room S-047

Stanford, CA 94305

ACCEPTED MANUSCRIPT

Download English Version:

<https://daneshyari.com/en/article/8821453>

Download Persian Version:

<https://daneshyari.com/article/8821453>

[Daneshyari.com](https://daneshyari.com)