

## Accepted Manuscript

A comparison of contrast-free MRA at 3.0T in cases of intracranial aneurysms with or without subarachnoid hemorrhage

Ruifang Yan, Bo Zhang, Long Wang, Qiang Li, Fengmei Zhou, Jipeng Ren, Zhansheng Zhai, Zheng Li, Hongkai Cui



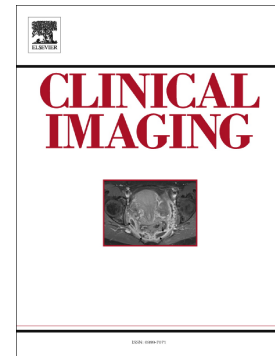

PII: S0899-7071(17)30207-3  
DOI: doi:[10.1016/j.clinimag.2017.10.012](https://doi.org/10.1016/j.clinimag.2017.10.012)  
Reference: JCT 8329

To appear in:

Received date: 27 May 2017  
Revised date: 3 October 2017  
Accepted date: 19 October 2017

Please cite this article as: Ruifang Yan, Bo Zhang, Long Wang, Qiang Li, Fengmei Zhou, Jipeng Ren, Zhansheng Zhai, Zheng Li, Hongkai Cui , A comparison of contrast-free MRA at 3.0T in cases of intracranial aneurysms with or without subarachnoid hemorrhage. The address for the corresponding author was captured as affiliation for all authors. Please check if appropriate. Jct(2017), doi:[10.1016/j.clinimag.2017.10.012](https://doi.org/10.1016/j.clinimag.2017.10.012)

This is a PDF file of an unedited manuscript that has been accepted for publication. As a service to our customers we are providing this early version of the manuscript. The manuscript will undergo copyediting, typesetting, and review of the resulting proof before it is published in its final form. Please note that during the production process errors may be discovered which could affect the content, and all legal disclaimers that apply to the journal pertain.

# **A comparison of contrast-free MRA at 3.0T in cases of intracranial aneurysms with or without subarachnoid hemorrhage**

Ruifang Yan<sup>1</sup>, MD; Bo Zhang<sup>2</sup>; Long Wang<sup>3</sup>; Qiang Li<sup>1</sup>; Fengmei Zhou<sup>1</sup>; Jipeng Ren<sup>1</sup>; Zhansheng Zhai<sup>1</sup>; Zheng Li<sup>1</sup>; Hongkai Cui<sup>1\*</sup>, MD

## **Institutional Affiliation**

<sup>1</sup> Department of Imaging, The First Affiliated Hospital, Xinxiang Medical University, Henan Province, China.

<sup>2</sup> Clinical laboratory, People's Liberation Army of central 371 hospital , Henan Province, China.

<sup>3</sup> Department of Neurosurgery, The Third Affiliated Hospital, Xinxiang Medical University, Henan Province, China.

**\*Corresponding Author:** Hongkai Cui

**Address:** No.88, Jian Kang Road, Weihui, 453100, Henan Province, China

**E-Mail:** cuihongkai1980@163.com

**Phone:** 0086-0373-4402942

**Fax.** 0086-0373-4402573

## **ABSTRACT**

**Purpose:** To determine the diagnostic accuracy of contrast-free MRA at 3.0T for detection of intracranial aneurysms in patients with subarachnoid hemorrhage.

Download English Version:

<https://daneshyari.com/en/article/8821510>

Download Persian Version:

<https://daneshyari.com/article/8821510>

[Daneshyari.com](https://daneshyari.com)