

## Accepted Manuscript

Nonfatal air embolism complicating percutaneous CT-guided lung biopsy and VATS marking: Four cases from a single institution

Rika Yoshida, Takeshi Yoshizako, Megumi Nakamura, Shinji Ando, Mitsunari Maruyama, Minako Maruyama, Yoshikazu Takinami, Yukihisa Tamaki, Tomonori Nakamura, Hajime Kitagaki



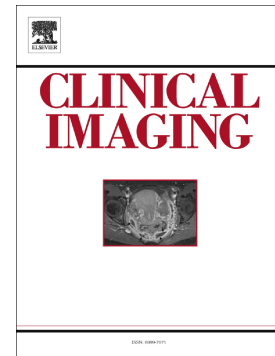

PII: S0899-7071(17)30205-X  
DOI: doi:[10.1016/j.clinimag.2017.10.010](https://doi.org/10.1016/j.clinimag.2017.10.010)  
Reference: JCT 8327

To appear in:

Received date: 2 July 2017  
Revised date: 14 October 2017  
Accepted date: 16 October 2017

Please cite this article as: Rika Yoshida, Takeshi Yoshizako, Megumi Nakamura, Shinji Ando, Mitsunari Maruyama, Minako Maruyama, Yoshikazu Takinami, Yukihisa Tamaki, Tomonori Nakamura, Hajime Kitagaki, Nonfatal air embolism complicating percutaneous CT-guided lung biopsy and VATS marking: Four cases from a single institution. The address for the corresponding author was captured as affiliation for all authors. Please check if appropriate. Jct(2017), doi:[10.1016/j.clinimag.2017.10.010](https://doi.org/10.1016/j.clinimag.2017.10.010)

This is a PDF file of an unedited manuscript that has been accepted for publication. As a service to our customers we are providing this early version of the manuscript. The manuscript will undergo copyediting, typesetting, and review of the resulting proof before it is published in its final form. Please note that during the production process errors may be discovered which could affect the content, and all legal disclaimers that apply to the journal pertain.

**Nonfatal air embolism complicating percutaneous CT-guided lung biopsy and  
VATS marking: four cases from a single institution**

Rika Yoshida<sup>1</sup>, Takeshi Yoshizako<sup>1</sup>, Megumi Nakamura<sup>1</sup>, Shinji Ando<sup>1</sup>  
Mitsunari Maruyama<sup>1</sup>, Minako Maruyama<sup>1</sup>, Yoshikazu Takinami<sup>2</sup>, Yukihiisa Tamaki<sup>3</sup>,  
Tomonori Nakamura<sup>4</sup>, Hajime Kitagaki<sup>1</sup>

1: Department of Radiology, Shimane University, Faculty of Medicine

2: Department of Emergency, Shimane University, Faculty of Medicine

3: Department of Radiation Oncology, Shimane University, Faculty of Medicine

4: Department of Radiology, Matsue Seikyo Hospital

**Funding:** None.

**Conflict of interest:** All authors *have no conflict of interest to declare.*

Address for correspondence:

Rika Yoshida, M.D., Department of Radiology, Shimane University, Faculty of  
Medicine, 89-1, Enya-cho, Izumo, Shimane, 693-8501, Japan.

Phone: +81-853-20-2289; Fax: +81-853-20-2286 ; E-mail: ryoshida0917@yahoo.co.jp

Download English Version:

<https://daneshyari.com/en/article/8821541>

Download Persian Version:

<https://daneshyari.com/article/8821541>

[Daneshyari.com](https://daneshyari.com)