

Accepted Manuscript

The ectopic accessory parotid system: A new patient, studied through magnetic resonance imaging

Mainak Dutta, Indranil Chatterjee, Soham Roy

PII: S0899-7071(17)30179-1
DOI: [doi:10.1016/j.clinimag.2017.09.013](https://doi.org/10.1016/j.clinimag.2017.09.013)
Reference: JCT 8314

To appear in:

Received date: 4 August 2017
Revised date: 15 September 2017
Accepted date: 20 September 2017

Please cite this article as: Mainak Dutta, Indranil Chatterjee, Soham Roy , The ectopic accessory parotid system: A new patient, studied through magnetic resonance imaging. The address for the corresponding author was captured as affiliation for all authors. Please check if appropriate. Jct(2017), doi:[10.1016/j.clinimag.2017.09.013](https://doi.org/10.1016/j.clinimag.2017.09.013)

This is a PDF file of an unedited manuscript that has been accepted for publication. As a service to our customers we are providing this early version of the manuscript. The manuscript will undergo copyediting, typesetting, and review of the resulting proof before it is published in its final form. Please note that during the production process errors may be discovered which could affect the content, and all legal disclaimers that apply to the journal pertain.



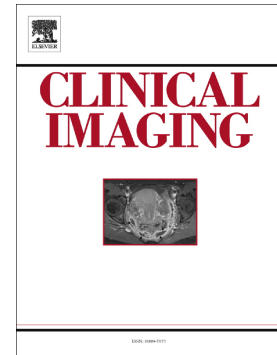

The Ectopic Accessory Parotid System:**A New Patient, Studied through Magnetic Resonance Imaging**

Mainak Dutta¹ MS

Indranil Chatterjee² MS, DNB, MCh (Pediatric Surgery)

Soham Roy³ MD, FACS, FAAP

1 = Department of Otorhinolaryngology and Head-Neck Surgery

Medical College and Hospital, Kolkata, India

2= Department of Pediatric Surgery

Medical College and Hospital, Kolkata, India

3 = Department of Otorhinolaryngology and Head-Neck Surgery

Children's Memorial Hermann Hospital

University of Texas Medical School at Houston

Houston, Texas, USA

COMMUNICATING AUTHOR

Mainak Dutta

Department of Otorhinolaryngology and Head-Neck Surgery

Medical College and Hospital, Kolkata,

88, College Street

Kolkata - 700073

West Bengal, India

Email: duttamainak@yahoo.com

Phone: +91-9830737587

CONFLICT OF INTEREST: None.

FINANCIAL DISCLOSURE: None declared.

Download English Version:

<https://daneshyari.com/en/article/8821551>

Download Persian Version:

<https://daneshyari.com/article/8821551>

[Daneshyari.com](https://daneshyari.com)