

Accepted Manuscript

Assessment of myocardial viability based on dual-energy computed tomography in patients with chronic myocardial infarction: comparison with magnetic resonance imaging

Sang Jin Ha, Yeonggul Jang, Byoung Kwon Lee, In-Jeong Cho, Chi Young Shim, Geu-Ru Hong, Namsik Chung, Hyuk-Jae Chang



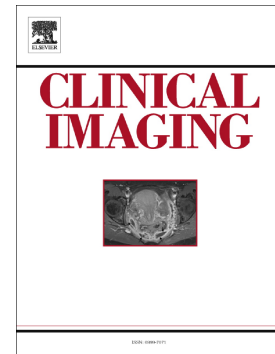

PII: S0899-7071(17)30112-2
DOI: doi: [10.1016/j.clinimag.2017.06.003](https://doi.org/10.1016/j.clinimag.2017.06.003)
Reference: JCT 8262

To appear in:

Received date: 23 January 2017
Revised date: 12 February 2017
Accepted date: 6 June 2017

Please cite this article as: Sang Jin Ha, Yeonggul Jang, Byoung Kwon Lee, In-Jeong Cho, Chi Young Shim, Geu-Ru Hong, Namsik Chung, Hyuk-Jae Chang , Assessment of myocardial viability based on dual-energy computed tomography in patients with chronic myocardial infarction: comparison with magnetic resonance imaging, (2017), doi: [10.1016/j.clinimag.2017.06.003](https://doi.org/10.1016/j.clinimag.2017.06.003)

This is a PDF file of an unedited manuscript that has been accepted for publication. As a service to our customers we are providing this early version of the manuscript. The manuscript will undergo copyediting, typesetting, and review of the resulting proof before it is published in its final form. Please note that during the production process errors may be discovered which could affect the content, and all legal disclaimers that apply to the journal pertain.

Assessment of myocardial viability based on dual-energy computed tomography in patients with chronic myocardial infarction: comparison with magnetic resonance imaging

Sang Jin Ha MD, PhD^{#a}, Yeonggul Jang BS^{#b,c}, Byoung Kwon Lee MD^d, In-Jeong Cho MD^e, Chi Young Shim MD, PhD^e, Geu-Ru Hong MD^e, Namsik Chung MD, PhD^e and Hyuk-Jae Chang MD, PhD^{c,e}

^aDivision of Cardiology, Department of Internal Medicine, Gangneung Asan Hospital, University of Ulsan College of Medicine, Gangneung, Korea

^bBrain Korea 21 Project for Medical Science Yonsei University, Korea

^cIntegrative Cardiovascular Imaging Research Center, Yonsei University College of Medicine, Seoul, South Korea

^dDepartment of Internal Medicine, Yonsei University Gangnam Severance Hospital, Seoul, Korea.

^eDivision of Cardiology, Department of Internal Medicine, Severance Cardiovascular Hospital, Yonsei University College of Medicine, 250 Seongsanno, Seodaemun-gu, Seoul 120-752, Korea

These authors contributed equally to this work.

Correspondence: Hyuk-Jae Chang, MD, PhD

Cardiology Division, Department of Internal Medicine Yonsei University College of Medicine, 250

Seungsanno, Seodaemun-gu, Seoul, Republic of Korea 120-752

Phone: +82-2-2228-8302, FAX: +82-2-393-2041

Email: HJCHANG@yuhs.ac

Download English Version:

<https://daneshyari.com/en/article/8821590>

Download Persian Version:

<https://daneshyari.com/article/8821590>

[Daneshyari.com](https://daneshyari.com)