

Accepted Manuscript

The mammary ridge—A case report of multiple ectopic breast masses

Rebecca Oudsema, William Simpson, Janet Szabo, Laurie R. Margolies



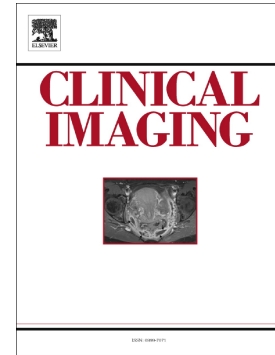

PII: S0899-7071(17)30091-8
DOI: doi: [10.1016/j.clinimag.2017.05.012](https://doi.org/10.1016/j.clinimag.2017.05.012)
Reference: JCT 8250

To appear in:

Received date: 8 March 2017
Revised date: 8 May 2017
Accepted date: 10 May 2017

Please cite this article as: Rebecca Oudsema, William Simpson, Janet Szabo, Laurie R. Margolies, The mammary ridge—A case report of multiple ectopic breast masses, (2017), doi: [10.1016/j.clinimag.2017.05.012](https://doi.org/10.1016/j.clinimag.2017.05.012)

This is a PDF file of an unedited manuscript that has been accepted for publication. As a service to our customers we are providing this early version of the manuscript. The manuscript will undergo copyediting, typesetting, and review of the resulting proof before it is published in its final form. Please note that during the production process errors may be discovered which could affect the content, and all legal disclaimers that apply to the journal pertain.

Essential title page information

Title: The mammary ridge—a case report of multiple ectopic breast masses.

Authors

Dr. Rebecca Oudsema, MD ^a

Email: rebecca.chang@mountsinai.org

Dr. William Simpson, MD ^a

Email: William.SimpsonJr@mountsinai.org

Dr. Janet Szabo, MD ^a

Email: janet.szabo@mountsinai.org

Dr. Laurie R Margolies^a

Email: laurie.margolies@mountsinai.org

^a Mount Sinai Hospital

Department of Radiology Box 1234

One Gustave L Levy Place, New York, NY 10029, USA

Corresponding author: Rebecca Oudsema

Key terms: ectopic breast, accessory breast, aberrant breast, supernumerary breast, milk line, mammary ridge

Download English Version:

<https://daneshyari.com/en/article/8821647>

Download Persian Version:

<https://daneshyari.com/article/8821647>

[Daneshyari.com](https://daneshyari.com)