

Accepted Manuscript

Mass in thoracic spine: A case of a retained intradural extramedullary foreign body

Nakul Reddy, Peter Fata, Anthony Balzer, Pedro Diaz-Marchan, Christie Lincoln



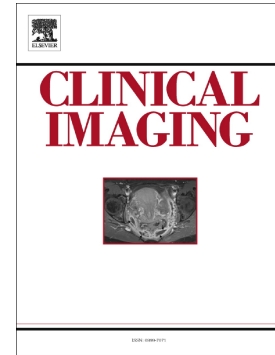

PII: S0899-7071(17)30089-X
DOI: doi: [10.1016/j.clinimag.2017.05.011](https://doi.org/10.1016/j.clinimag.2017.05.011)
Reference: JCT 8249

To appear in:

Received date: 20 January 2017
Revised date: 24 April 2017
Accepted date: 9 May 2017

Please cite this article as: Nakul Reddy, Peter Fata, Anthony Balzer, Pedro Diaz-Marchan, Christie Lincoln, Mass in thoracic spine: A case of a retained intradural extramedullary foreign body, (2017), doi: [10.1016/j.clinimag.2017.05.011](https://doi.org/10.1016/j.clinimag.2017.05.011)

This is a PDF file of an unedited manuscript that has been accepted for publication. As a service to our customers we are providing this early version of the manuscript. The manuscript will undergo copyediting, typesetting, and review of the resulting proof before it is published in its final form. Please note that during the production process errors may be discovered which could affect the content, and all legal disclaimers that apply to the journal pertain.

Thorn in My Spine: A case of a retained intradural extramedullary foreign body

Nakul Reddy, MD

Peter Fata, MD

Anthony Balzer, MD

Pedro Diaz-Marchan, MD

Christie Lincoln, MD

All authors affiliated with:

Baylor College of Medicine

Department of Radiology

One Baylor Plaza

BCM 360

Houston TX 77030

Corresponding Author: Anthony Balzer, MD

Email Address: balzer@bcm.edu

Present Address: Baylor College of Medicine – Dept of Radiology, One Baylor Plaza, BCM 360, Houston TX 77030

Funding: This research did not receive any specific grant from funding agencies in the public, commercial, or not-for-profit sectors.

Keywords: Foreign body, Thoracic spine, Spine MRI

Download English Version:

<https://daneshyari.com/en/article/8821648>

Download Persian Version:

<https://daneshyari.com/article/8821648>

[Daneshyari.com](https://daneshyari.com)