

Accepted Manuscript

Clinical and cross-sectional imaging features of spontaneous pancreatic pseudocyst-portal vein fistula

Francesco Alessandrino, Corinne Strickland, Amirkasra Mojtahed, Steven C. Eberhardt, Koenraad J. Morteale



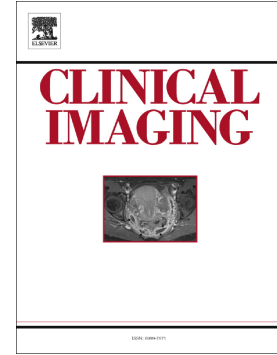

PII: S0899-7071(17)30055-4
DOI: doi: [10.1016/j.clinimag.2017.03.018](https://doi.org/10.1016/j.clinimag.2017.03.018)
Reference: JCT 8223

To appear in:

Received date: 3 October 2016
Revised date: 23 March 2017
Accepted date: 29 March 2017

Please cite this article as: Francesco Alessandrino, Corinne Strickland, Amirkasra Mojtahed, Steven C. Eberhardt, Koenraad J. Morteale, Clinical and cross-sectional imaging features of spontaneous pancreatic pseudocyst-portal vein fistula. The address for the corresponding author was captured as affiliation for all authors. Please check if appropriate. Jct(2017), doi: [10.1016/j.clinimag.2017.03.018](https://doi.org/10.1016/j.clinimag.2017.03.018)

This is a PDF file of an unedited manuscript that has been accepted for publication. As a service to our customers we are providing this early version of the manuscript. The manuscript will undergo copyediting, typesetting, and review of the resulting proof before it is published in its final form. Please note that during the production process errors may be discovered which could affect the content, and all legal disclaimers that apply to the journal pertain.

Clinical and Cross-sectional Imaging Features of Spontaneous Pancreatic

Pseudocyst-Portal Vein Fistula

Francesco Alessandrino, MD¹; Corinne Strickland, MD MS^{1,2}; Amirkasra Mojtahed, MD²;

Steven C. Eberhardt, MD² and Koenraad J. Morteale, MD¹

¹Division of Abdominal Imaging, Department of Radiology,

Beth Israel Deaconess Medical Center, Harvard Medical School, Boston

²Department of Radiology,

University of New Mexico Hospital, Albuquerque

Corresponding author:

Francesco Alessandrino MD

Istituto di Radiologia

Universita' di Pavia

Viale Golgi 19

Pavia, Italy 27100

Phone: +39 0382503761

Fax: +39 0382503750

Email: pragia@hotmail.com

Download English Version:

<https://daneshyari.com/en/article/8821658>

Download Persian Version:

<https://daneshyari.com/article/8821658>

[Daneshyari.com](https://daneshyari.com)