

Accepted Manuscript

Spinal subdural abscess following repeat lumbar microdiscectomy: A case report of imaging findings for a rare infection

Shao Z. Chen, Adam L. Shimer, Nicholas C. Nacey

PII: S0899-7071(17)30078-5
DOI: doi: [10.1016/j.clinimag.2017.04.010](https://doi.org/10.1016/j.clinimag.2017.04.010)
Reference: JCT 8238

To appear in:

Received date: 19 January 2017
Revised date: 17 April 2017
Accepted date: 25 April 2017

Please cite this article as: Shao Z. Chen, Adam L. Shimer, Nicholas C. Nacey , Spinal subdural abscess following repeat lumbar microdiscectomy: A case report of imaging findings for a rare infection. The address for the corresponding author was captured as affiliation for all authors. Please check if appropriate. Jct(2017), doi: [10.1016/j.clinimag.2017.04.010](https://doi.org/10.1016/j.clinimag.2017.04.010)

This is a PDF file of an unedited manuscript that has been accepted for publication. As a service to our customers we are providing this early version of the manuscript. The manuscript will undergo copyediting, typesetting, and review of the resulting proof before it is published in its final form. Please note that during the production process errors may be discovered which could affect the content, and all legal disclaimers that apply to the journal pertain.



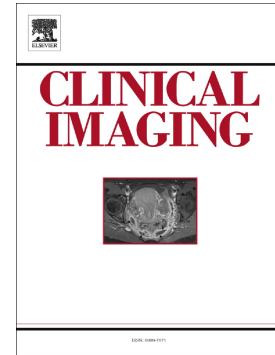

Spinal Subdural Abscess Following Repeat Lumbar Microdisectomy: A Case Report of
Imaging Findings for a Rare Infection

Shao Z Chen¹, Adam L Shimer², and Nicholas C Nacey³.

1. University of Virginia School of Medicine
2. University of Virginia, Department of Orthopedics
3. University of Virginia, Department of Radiology and Medical Imaging

Corresponding Author Contact Information:

Nicholas C Nacey, MD

University of Virginia

Department of Radiology and Medical Imaging

1215 Lee St

PO Box 800170

Charlottesville, VA 22908-0170

E-mail: ncn5t@hscmail.mcc.virginia.edu

Download English Version:

<https://daneshyari.com/en/article/8821679>

Download Persian Version:

<https://daneshyari.com/article/8821679>

[Daneshyari.com](https://daneshyari.com)