### Accepted Manuscript

Gastrointestinal stromal tumor presenting as a right adnexal mass with histopathologic correlation

Etan Dayan, Hongfa Zhu, Alan B. Copperman, Sara Lewis, Amita Kamath

PII: S0899-7071(17)30085-2

DOI: doi: 10.1016/j.clinimag.2017.05.006

Reference: JCT 8244

To appear in:

Received date: 27 February 2017 Revised date: 30 April 2017 Accepted date: 1 May 2017

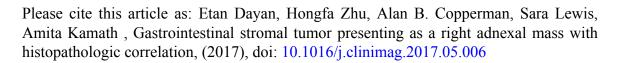

This is a PDF file of an unedited manuscript that has been accepted for publication. As a service to our customers we are providing this early version of the manuscript. The manuscript will undergo copyediting, typesetting, and review of the resulting proof before it is published in its final form. Please note that during the production process errors may be discovered which could affect the content, and all legal disclaimers that apply to the journal pertain.



## **ACCEPTED MANUSCRIPT**

# Gastrointestinal stromal tumor presenting as a right adnexal mass with histopathologic correlation.

#### Case Report

#### Etan Dayan

Department of Radiology, Icahn School of Medicine at Mount Sinai, One Gustave Levy Place, New York, NY 10029

#### Hongfa Zhu

The Lillian and Henry Stratton—Hans Popper Department of Pathology, Icahn School of Medicine at Mount Sinai, One Gustave Levy Place, New York, NY 10029

#### Alan B. Copperman

Department of Obstetrics, Gynecology and Reproductive Science, Icahn School of Medicine at Mount Sinai, One Gustave Levy Place, New York, NY 10029

#### Sara Lewis

Department of Radiology, Icahn School of Medicine at Mount Sinai, One Gustave Levy Place, New York, NY 10029

#### Amita Kamath

Department of Radiology, Icahn School of Medicine at Mount Sinai, One Gustave Levy Place, New York, NY 10029

#### Download English Version:

## https://daneshyari.com/en/article/8821681

Download Persian Version:

https://daneshyari.com/article/8821681

**Daneshyari.com**