

Accepted Manuscript

Magnetic resonance imaging characteristics of granulomatous mastitis

Amanda N. Chu, Stephen J. Seiler, Jody C. Hayes, Rachel Wooldridge, Jessica H. Porembka, Basak Dogan



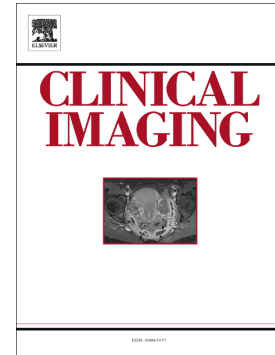

PII: S0899-7071(17)30049-9
DOI: doi: [10.1016/j.clinimag.2017.03.012](https://doi.org/10.1016/j.clinimag.2017.03.012)
Reference: JCT 8217

To appear in:

Received date: 24 December 2016
Revised date: 28 February 2017
Accepted date: 10 March 2017

Please cite this article as: Amanda N. Chu, Stephen J. Seiler, Jody C. Hayes, Rachel Wooldridge, Jessica H. Porembka, Basak Dogan , Magnetic resonance imaging characteristics of granulomatous mastitis. The address for the corresponding author was captured as affiliation for all authors. Please check if appropriate. Jct(2017), doi: [10.1016/j.clinimag.2017.03.012](https://doi.org/10.1016/j.clinimag.2017.03.012)

This is a PDF file of an unedited manuscript that has been accepted for publication. As a service to our customers we are providing this early version of the manuscript. The manuscript will undergo copyediting, typesetting, and review of the resulting proof before it is published in its final form. Please note that during the production process errors may be discovered which could affect the content, and all legal disclaimers that apply to the journal pertain.

Title: Magnetic Resonance Imaging Characteristics of Granulomatous Mastitis

Authors:

Amanda N. Chu, M.D.,

The University of Texas Southwestern Medical Center

228 Chestnut Creek Crossing

Dardenne Prairie, MO; USA 63368

Phone number: 636-947-4480

Email: ankimber@gmail.com

Stephen J. Seiler, M.D.,

Department of Radiology

The University of Texas Southwestern Medical Center

5323 Harry Hines Boulevard MC 8896

Dallas, TX; USA 75390-8896

Phone number: 214-645-2554

Fax number: 214-645-2596

Email: Stephen.Seiler@UTSouthwestern.edu

Jody C. Hayes, M.D.,

Department of Radiology

The University of Texas Southwestern Medical Center

5323 Harry Hines Boulevard MC8896

Dallas, TX; USA 75390-8896

Phone number: 214-645-2554

Fax number: 214-645-2596

Email: Jody.Hayes@UTSouthwestern.edu

Rachel Wooldridge, M.D.,

Division of Surgical Oncology

The University of Texas Southwestern Medical Center

5323 Harry Hines Boulevard MC 8896

Dallas, TX; USA 75390-8896

Phone number: 214-648-5890

Fax number: 214-645-2596

Email: Rachel.Wooldridge@UTSouthwestern.edu

Jessica H. Porembka, M.D., (Corresponding author)

Department of Radiology

The University of Texas Southwestern Medical Center

5323 Harry Hines Boulevard MC 8896

Dallas, TX; USA 75390-8896

***Title page with author identifiers**

Phone number: 214-645-2554

Fax number: 214-645-2596

Email: Jessica.Porembka@utsouthwestern.edu

Corresponding Author:

Jessica H. Porembka, M.D.

Department of Radiology

The University of Texas Southwestern Medical Center

5323 Harry Hines Boulevard MC 8896

Dallas, TX; USA 75390-8896

Phone: 214-645-2554

Download English Version:

<https://daneshyari.com/en/article/8821722>

Download Persian Version:

<https://daneshyari.com/article/8821722>

[Daneshyari.com](https://daneshyari.com)