Radiology Case Reports xxx (2016) 1–6

Available online at www.sciencedirect.com

ScienceDirect

journal homepage: http://Elsevier.com/locate/radcr

Case Report

Recurrent solitary fibrous tumor of lumbar spine with vertebral body involvement: imaging features and differential diagnosis with report of a case

Zerwa Farooq MD[*], *Zain Badar MD*, *Daniel Zaccarini MD*, *Felix B. Tavernier MD, MS, MT*, *Anthony Mohamed MD*, *Rajiv Mangla MD*

Department of Radiology, SUNY Upstate Medical Center, 750 E Adams St, Syracuse, New York 13210, USA

ARTICLE INFO

Article history:
Received 14 July 2016
Received in revised form
16 August 2016
Accepted 21 August 2016
Available online xxx

Keywords:
Solitary fibrous tumor
Mesenchymal tumor
Hemangiopericytomas

ABSTRACT

Solitary fibrous tumors (SFTs) of the spine are exceedingly rare tumors of mesenchymal origin. Most spinal SFTs arise from the thoracic spine, followed by cervical spine, and last lumbar spine with only 6 cases reported in literature. SFTs represent a wide range of neoplasms, ranging from benign to malignant. These tumors can develop a late recurrence, even after a decade or more of initial presentation, requiring long-term follow-up. We present a case of recurrent SFT of the lumbar spine with vertebral body involvement, presenting more than a decade after initial resection. It was initially misdiagnosed as a paraganglioma. To the best of our knowledge, there have been only 3 previous cases reporting SFT with vertebral body involvement.

Introduction

Solitary fibrous tumors (SFTs), previously grouped together with hemangiopericytomas, are rare soft-tissue tumors mostly occurring in the thoracic region but can arise anywhere in the body [1–3]. Spinal SFTs are a rare entity with the most common location being thoracic spine followed by cervical and lastly lumbosacral spine [4–10]. SFTs are mesenchymal in origin as proved by immunohistochemistry; however, histologically, these appear as haphazardly arranged spindle cells with interspersed hypocellular collagenous areas. A histopathologic differential diagnosis for SFT includes sarcomatoid carcinoma that displays additional nuclear atypia and a malignant glandular component. Synovial sarcoma is another differential that demonstrates more primitive and hyperchromatic chromatin with increased mitotic activity. CD34 is usually negative in synovial sarcoma [11]. Mesenchymal chondrosarcoma may show a similar vascular pattern, however, would demonstrate cartilaginous growth [11]. Nuclear labeling for STAT6 is highly specific for SFT and is related to the NAB2-STAT6 gene fusion [11].

Most of these lesions have a benign course, but local recurrence and metastasis have been reported in a number of cases [12]. In terms of malignant potential, pleural SFTs are

Competing Interests: The authors have declared that no competing interests exist.

* *Corresponding author.*
E-mail address: zerwafarooq@gmail.com (Z. Farooq).

http://dx.doi.org/10.1016/j.radcr.2016.08.012

more likely to be malignant when compared with extrapleural tumors [13]. We present a case of spinal SFT involving lumbar vertebral body. It was previously misdiagnosed as a paraganglioma and only appropriately characterized after recurrence.

Case report

A 73-year-old man with history of treated prostate cancer, presented originally with complaint of left lower-extremity weakness and numbness that was progressively getting worse over the last few years. Additional complaints included chronic low back pain and constipation.

Physical examination revealed diminished sensation along the left groin, anterior thigh and calf. The strength in right lower extremity was reported as 4 of 5, and left lower extremity was reported as 3 of 5. The patient was originally diagnosed in 1992, with a lumbar spinal tumor known to be a paraganglioma, for which he had undergone surgical resection at the time, followed by combination intensity-modulated radiation therapy and proton therapy in 2002. The patient was followed by a physician from an outside facility since 2012, and in 2015, he was referred to our facility for a second opinion, as the lumbar lesion was thought to be increasing in the interim (Figs 1A and B). He presented to our facility with the above mentioned chief complaint, where computed tomography (CT) imaging displayed expansion of canal by isodense soft-tissue mass with accompanying osseous destruction (Figs 2A-D). Further evaluation with a magnetic resonance imaging (MRI) scan demonstrated the mass to be hypointense on T1-weighted and T2-weighted imaging, with T1 postcontrast imaging showing homogenous enhancement of the lesion (Figs 3A-C).

The patient then underwent anterior L1 corpectomy, durotomy repair, anterior T11-L2 fusion, posterior T11-L3 fusion for removal of lesion at the L1 vertebral level. The mass was approximately 6.9 × 6.5 × 2.5 cm in size. Pathology specimens were obtained from the L1 vertebral body and the adjacent dura. These specimens demonstrated spindle cell lesion with interspersed collagen and small vascular spaces (Fig. 4). A synovial sarcoma was ruled out, as a positive CD34 stain was observed (Fig. 5). Nonetheless, a confirmatory histopathologic diagnosis of SFT was further displayed by a positive STAT6 stain (Fig. 6).

Discussion

SFT is a soft-tissue neoplasm of mesenchymal origin. These rare lesions usually arise from an intrathoracic location; however, literature has reported extrathoracic locations as well, such as spinal cord, head and neck, extremities, abdominal and pelvic organs, and retroperitoneum [14–16]. To the best of our knowledge, there have been only 3 reported cases of SFT resulting in vertebral body involvement [5,17,18].

SFTs have been previously grouped together with hemangiopericytomas. As pleura was the most common site of involvement, the neoplasm was initially thought to be mesothelial in origin; however, further characterization with immunohistochemical stains as well as its ubiquitous presence resolved the matter and determined the mesenchymal origin of the tumor [19]. SFT can present in a wide range of age groups with peak incidence noted in fifth to seventh decade of life, with no gender predilection [20,21]. The histology is usually comprised of collagenous matrix with arrays of haphazardly arranged, uniform elongated spindle cells [21]. Immunohistochemistry displays positive stain for CD34 in SFTs [21]. With the identification of CD34 and STAT6 in SFTs, the diagnosis has become somewhat less elusive than it used to be.

Furthermore, radiographic features on plain films demonstrate erosive soft-tissue mass in spinal column or appendage. A contrast-enhanced CT will show a smooth, well circumscribed homogenously enhancing soft-tissue mass with possible erosion of adjacent osseous structures. No

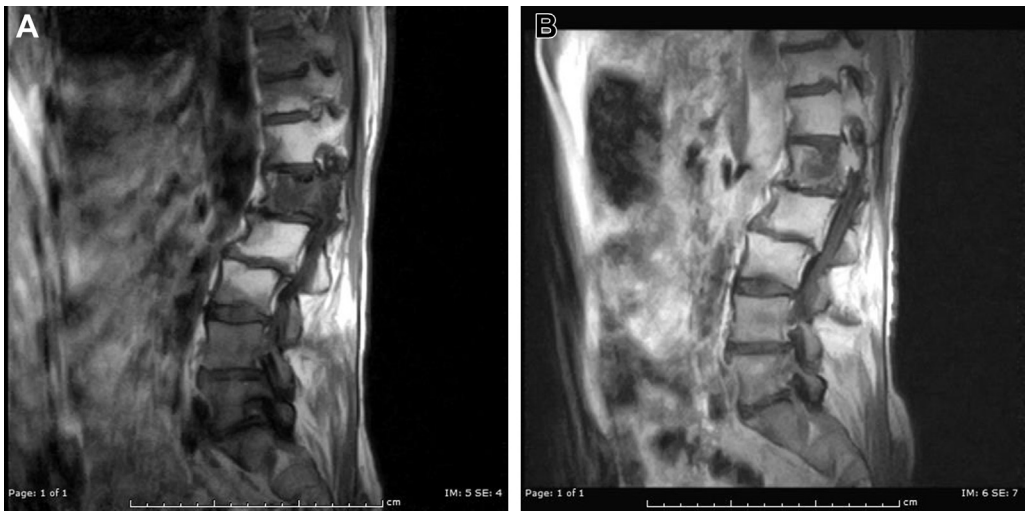

Fig. 1 – (A) T1 sagittal precontrast image from a study in 2014 demonstrates hypointense lesion with irregular margins and osseous destruction at L1 vertebral level. (B) T1 sagittal postcontrast image from a study in 2014 demonstrates mild heterogeneous enhancement of the lesion at L1 vertebral level.