## **CASE REPORT - OPEN ACCESS**

International Journal of Surgery Case Reports 51 (2018) 29-32



Contents lists available at ScienceDirect

# **International Journal of Surgery Case Reports**

journal homepage: www.casereports.com



# Bilateral vertebral artery transection following blunt trauma



Theresa Elder\*, Faiz Tuma

Central Michigan University College of Medicine, Department of Surgery, 912 S. Washington Ave., Suite 1, Saginaw, MI 48601, United States

#### ARTICLE INFO

Article history:
Received 5 June 2018
Received in revised form 23 July 2018
Accepted 30 July 2018
Available online 15 August 2018

Keywords:
Vertebral artery injury
Vertebral artery dissection
BCVI
Carotid artery injury
Multiple trauma
Case report

#### ABSTRACT

*INTRODUCTION:* Blunt vertebral artery injury (BVI) is a potentially catastrophic event associated with a variety of trauma mechanisms, particularly in the setting of cervical spine injury. Early detection and treatment of BVI and blunt carotid artery injury (BCI) – collectively termed blunt cerebrovascular injuries (BCVI) – is a known determinant of favorable outcomes, except in the case of complete transection injuries. The limited existing reports of these injuries demonstrate a 100% mortality rate regardless of the management approach taken, and further investigation is essential in better understanding the nature of the injury and improving patient outcomes.

PRESENTATION OF CASE: A 55 year old previously healthy patient was brought to the Emergency Department following a motor vehicle collision. The patient was alert upon arrival to the ED and complained of neck pain. Initial assessment was significant for open fracture of the left upper extremity, swelling of the anterior neck, and no purposeful movements noted of the lower extremities. Shortly thereafter, the patient showed a sudden decline in mental status and became hemodynamically unstable. Focused Assessment with Sonography for Trauma was positive, and after remaining unstable despite resuscitation efforts, the patient was brought emergently to the operating room.

DISCUSSION: Following exploratory laparotomy for bleeding control and washout of the open fracture, CT angiogram of the head and neck was obtained. This revealed significant C5–C6 dissociation as well as bilateral vertebral artery transection and large prevertebral hematoma. Prior to any further surgical intervention, the patient's neurologic function continued to decline, and brain CT demonstrated infarcts in the posterior cerebral artery distribution. Brain death was confirmed the next day, and all care was subsequently withdrawn.

CONCLUSIONS: Analysis of outcomes in patients with BCVI suggests that BVI should be distinguished from the better-studied CVI. Each injury type has been found to possess its own distinct risk factors, likelihoods of progression, and surgical accessibility, all of which affect management. Data on complete vessel transections remains limited for all BCVIs, with no documented cases of bilateral BVI to date. Our case study supports the 100% mortality rate seen in previously reported BCVI transections. Furthermore, our findings suggest that BVI transections occur in patients with coexisting injuries, which challenges the ability to attribute a single neurologic outcome to any one injury.

© 2018 The Author(s). Published by Elsevier Ltd. on behalf of IJS Publishing Group Ltd. This is an open access article under the CC BY-NC-ND license (http://creativecommons.org/licenses/by-nc-nd/4.0/).

## 1. Introduction

Blunt vertebral artery injury (BVI) is a potentially catastrophic event associated with a variety of trauma mechanisms, particularly in the setting of cervical spine injury. With the implementation of more aggressive screening guidelines, the incidence of BVI appears to be higher than previously thought. Early detection and treatment of BVI is a known determinant of favorable outcomes [1], except in the case of complete transection injuries. Though reports are limited, these injuries have demonstrated a 100% mortality rate regardless of the management approach taken [2], and alternative

E-mail address: Elder1ta@cmich.edu (T. Elder).

approaches must be explored. We present a case of bilateral vertebral artery transection and its extensive neurologic sequelae seen in a patient at our institution.

This work has been reported in line with the SCARE criteria [3].

### 2. Presentation of case

A 55 year old previously healthy patient was brought to the Emergency Department following a motor vehicle collision. The patient was a restrained driver traveling 50 miles per hour when she was struck on the driver's side by another high-speed vehicle. The patient was trapped inside her vehicle and was extracted upon paramedic arrival to the scene. The patient was alert upon arrival to the ED and complained of neck pain. There was an obvious open fracture of the left upper extremity and swelling of the anterior

<sup>\*</sup> Corresponding author at: 2460 Pebble Beach Dr, Oakland, MI 48363, United States.

T. Elder, F. Tuma / International Journal of Surgery Case Reports 51 (2018) 29–32

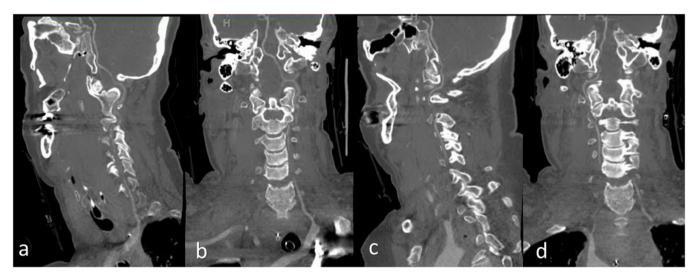

Fig. 1. CTA cervical spine. Sagittal (a) and Coronal (b) views of right vertebral artery demonstrating lack of visualization of mid-cervical segment at C4–C5 levels. Sagittal (c) and Coronal (d) views of left vertebral artery demonstrating lack of visualization beyond the origin, as well as at C2–C4 and a small segment at C1–C2 level. Prominent vasospasm versus dissection. Fracture dislocation with distraction at C5–C6.

neck. No purposeful movements were noted of the lower extremities. After initial assessment, the patient showed a sudden decline in mental status and was intubated for airway protection.

The patient was transferred to the nearest trauma facility, and was hemodynamically unstable upon arrival despite aggressive fluid resuscitation. Focused Assessment with Sonography for Trauma was positive in the right upper quadrant, warranting emergent exploratory laparotomy for control of blood loss. Intraoperative findings included a grade one liver laceration, grade one splenic laceration, and small mesenteric hematomas at the distal ileum and proximal transverse mesocolon. Approximately 400 ml of blood was evacuated from the peritoneal cavity. Systolic blood pressure was maintained in the 100s, which was monitored throughout the operation by arterial line. On post-operative reassessment, pupils were unequal but reactive bilaterally; Eyes opened to stimulation but no movements of the extremities were observed. CT angiogram of the head and neck revealed significant C5-C6 dissociation as well as bilateral vertebral artery injury and large prevertebral hematoma (Fig. 1).

Neurosurgery placed patient in a Halo tongue. Fluoroscopy revealed a very unstable cervical spine, but given the extent of vascular injuries, surgical stabilization was deemed inappropriate at this time. MRI and CT of cervical spine re-demonstrated complete dissociation at C5–C6 with bilateral vertebral artery transections and large prevertebral hematoma, as well as spinal cord contusion extending from C2–C7, with significant stenosis (Fig. 2). Head MRI and CT revealed infarcts in the posterior circulation distribution. Given the complexity of findings, neurosurgery recommended transfer to a tertiary care hospital for stabilization. The patient's neurologic function showed no signs of improvement. Cerebral perfusion scan confirmed brain death, at which time all care was withdrawn and the patient expired.

#### 3. Discussion

In light of recent literature suggesting an increasing prevalence of BVI, the best modalities of screening and treatment for these injuries is of ongoing debate. Despite continued efforts to identify risk factors and early signs of BVI, the vast array of presentations seen in these patients poses a challenge in formulating diagnostic and treatment guidelines.

Blunt vertebral and carotid artery injuries (BCI), collectively termed blunt cerebrovascular injuries (BCVI), can be classified

**Table 1**Biffl scale for blunt cerebrovascular injury.

Injury grade	Description
1	Luminal irregularity or dissection with <25% luminal narrowing
2	Dissection of intramural hematoma with >25% luminal narrowing, intraluminal
3	Pseudoaneurysm
4	Occlusion
5	Transection with free extravasation, hemodynamically significant arteriovenous fistulae

**Table 2** BCI, blunt carotid artery injury; BVI, blunt vertebral artery injury.

	BCI		BVI	
Worst injury grade	Total	Stroke	Total	Stroke
I	50	4 (8%)	33	2 (6%)
II	14	2 (14%)	13	5 (38%)
III	35	9 (26%)	15	4 (27%)
IV	8	4 (50%)	18	5 (28%)
V	7	7 (100%)	-	-

using a grading system based on angiographic appearance [4]. Developed by Biffl et al., this grading scale (Table 1) was initially formulated on the supposition that different vessel injury types had distinct responses to therapy, patterns which ultimately could help standardize management. However, while BCI demonstrated a linear relationship between injury grade and stroke risk (with higher injury grades associated with higher incidence of stroke), this relationship was not observed in BVI [5]. Furthermore, Biffl et al. saw no difference in mortality among grades I-IV BCVI, while reporting a 100% mortality rate for carotid artery transections (grade V). No vertebral artery transections were reported in this 2001 study, which is likely attributable to the difficulty in identifying the injury in patients prior to its rapidly fatal consequences (Table 2).

Since that time, there still are no BCVI studies which include patients with grade V BVI injuries, as was sustained in our patient. Maloney et al. [4] published a series of four blunt vertebral artery transection cases, all of which had fatal outcomes. The patients in these cases each developed signs of neurologic damage similar to that seen in our patient, however none survived long enough for specific assessment of cerebral ischemia. They concluded that the morbidity and mortality seen across all BCVI transections is

## Download English Version:

# https://daneshyari.com/en/article/8945962

Download Persian Version:

https://daneshyari.com/article/8945962

<u>Daneshyari.com</u>